

Collagen sponges

Clinical Applications

Fig. 4a: sacral pressure ulcer grade III (before)



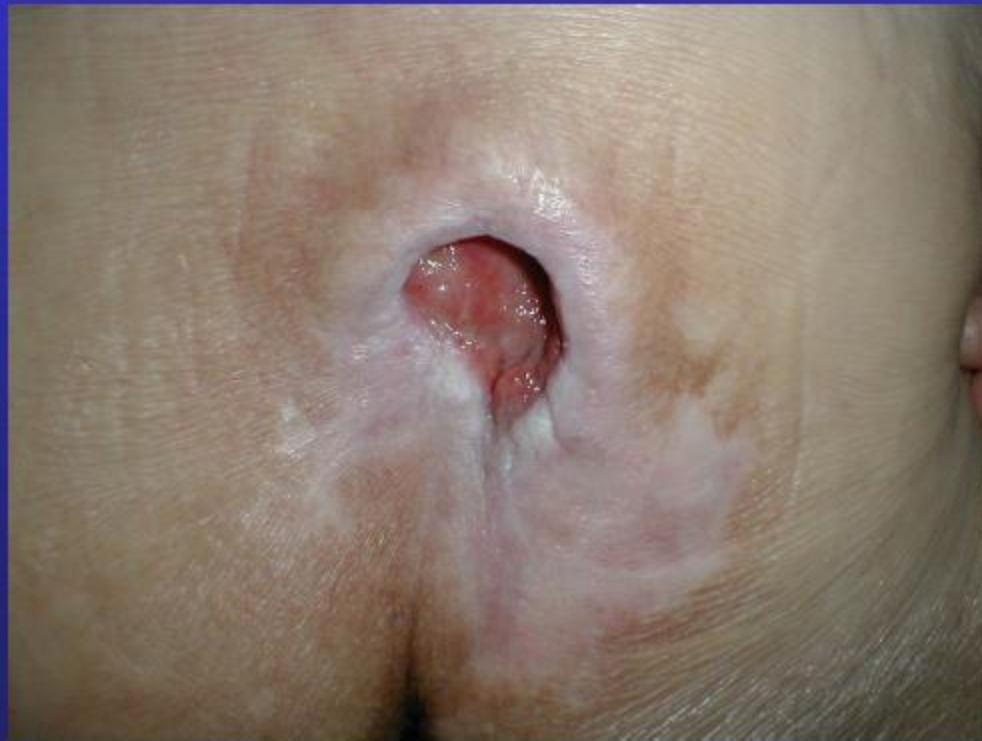

Fig. 4b: sacral pressure ulcer grade III (after)



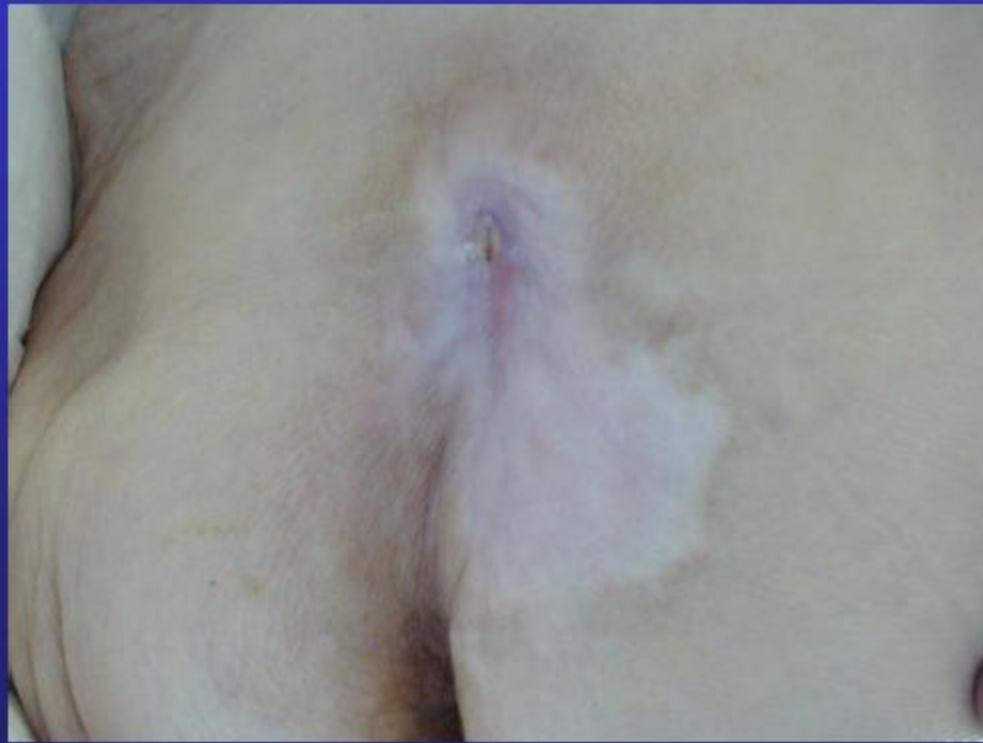

Fig. 5 mixed a/v ulcer: 8 nov 01



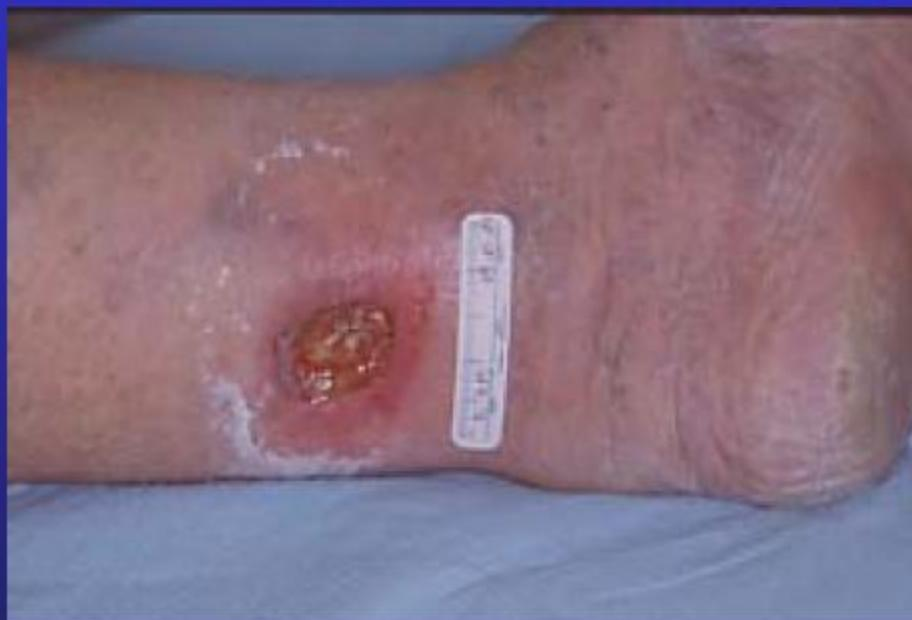

Fig. 5 b: 03/01/02



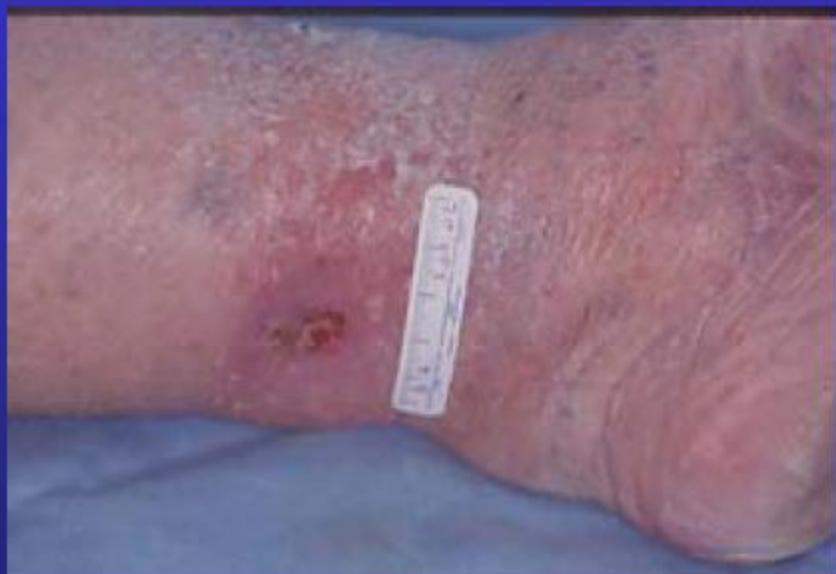

Fig. 5 c: 3 gen 02



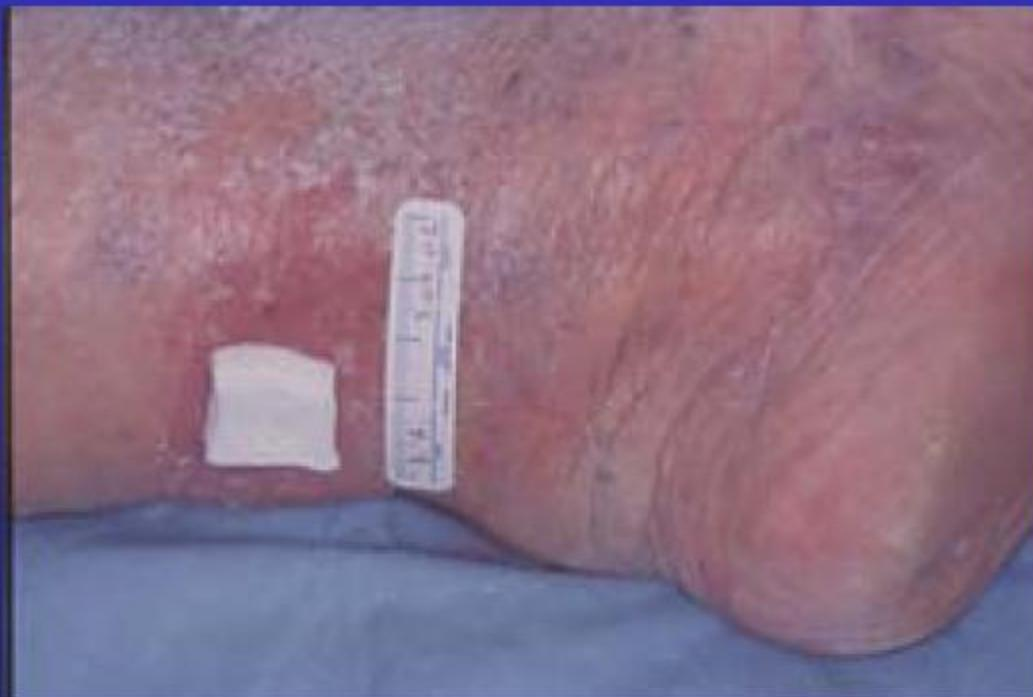

Fig. 5 d: 17/01/02



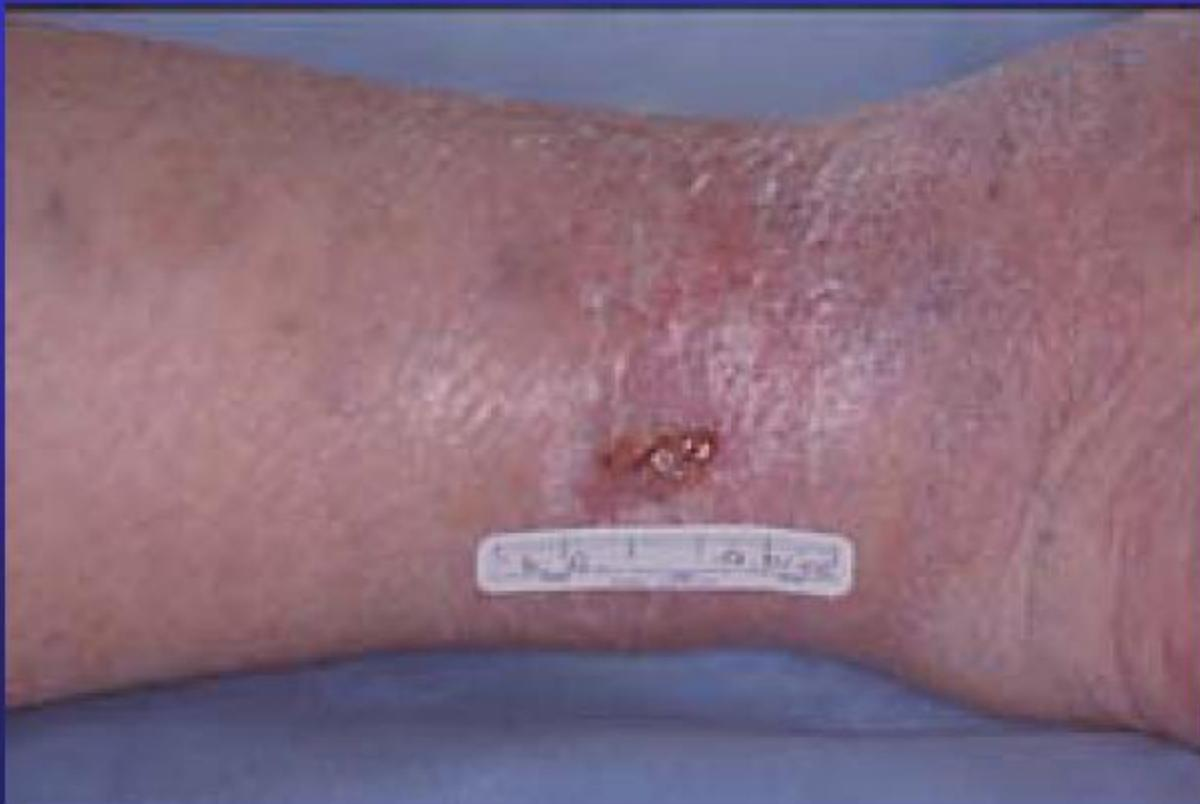

Fig. 6 a mixed a/v ulcer: 09/05/02



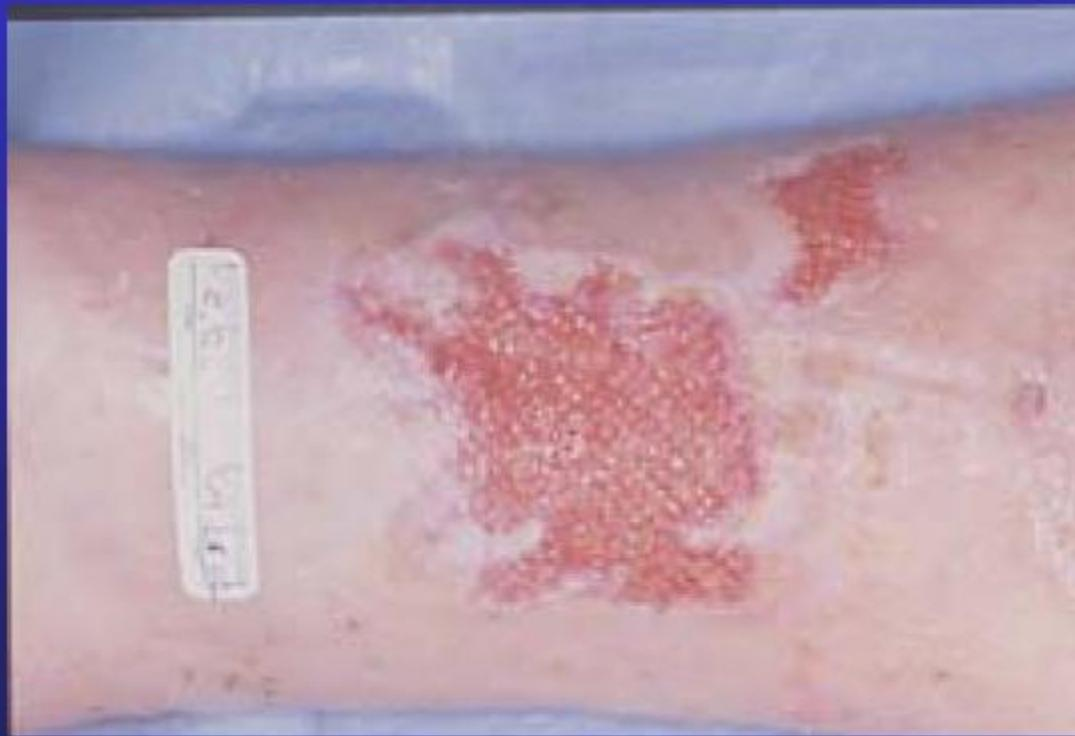

Fig. 6 b: 26/06/02



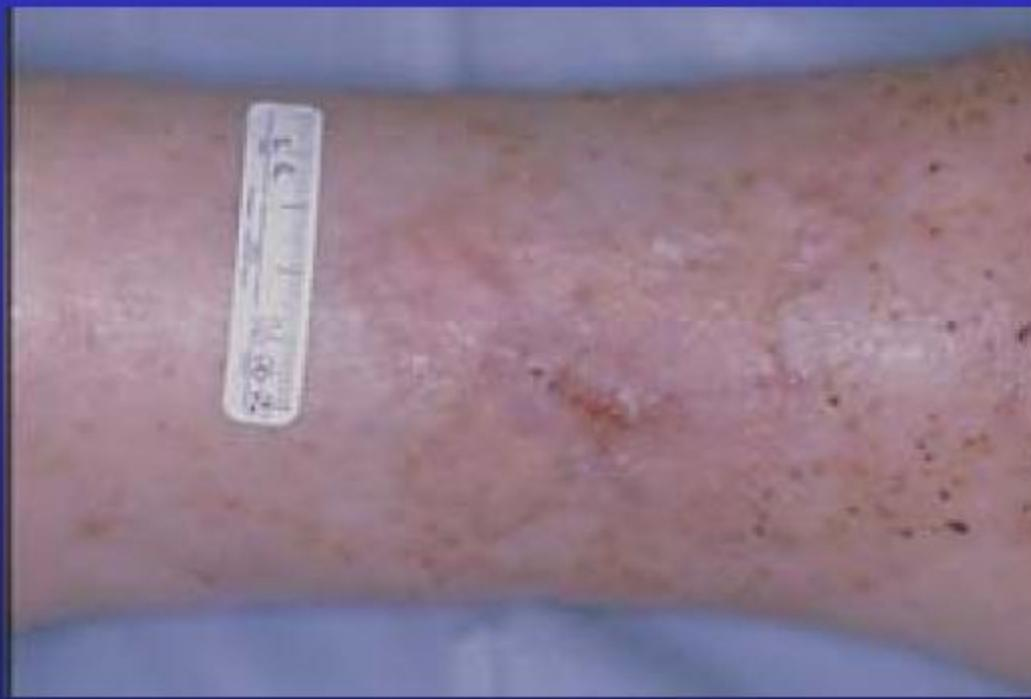

**ischemic
wound**



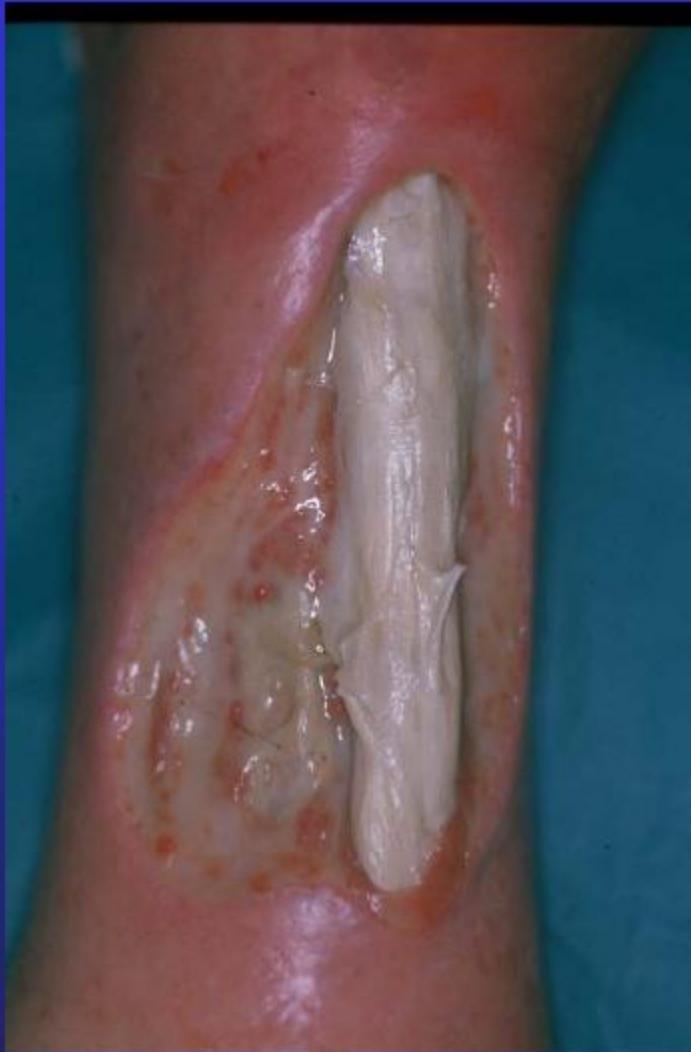

Collagen sponges
wound dressing
on site







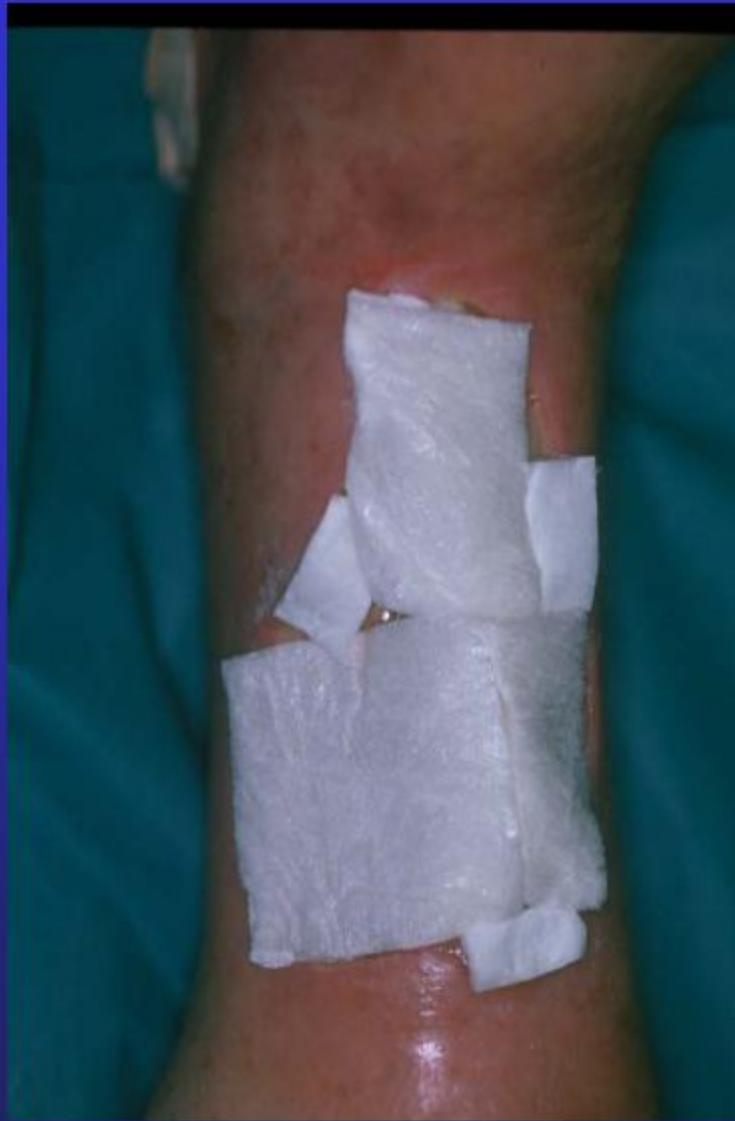

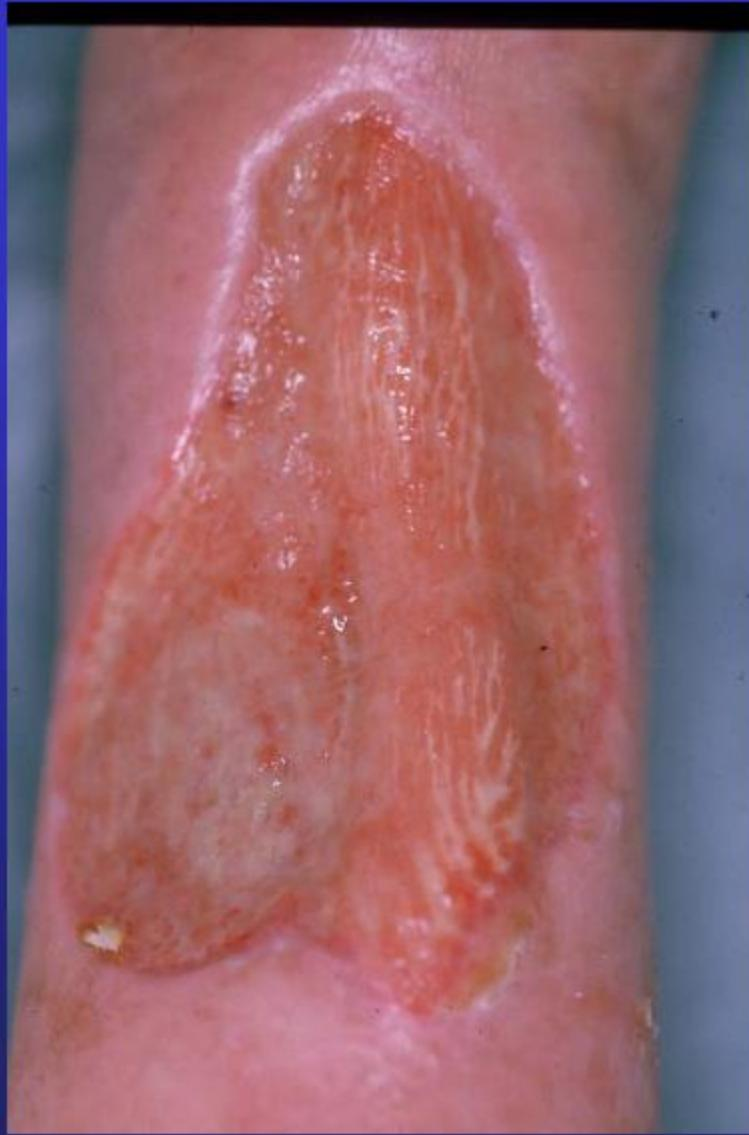

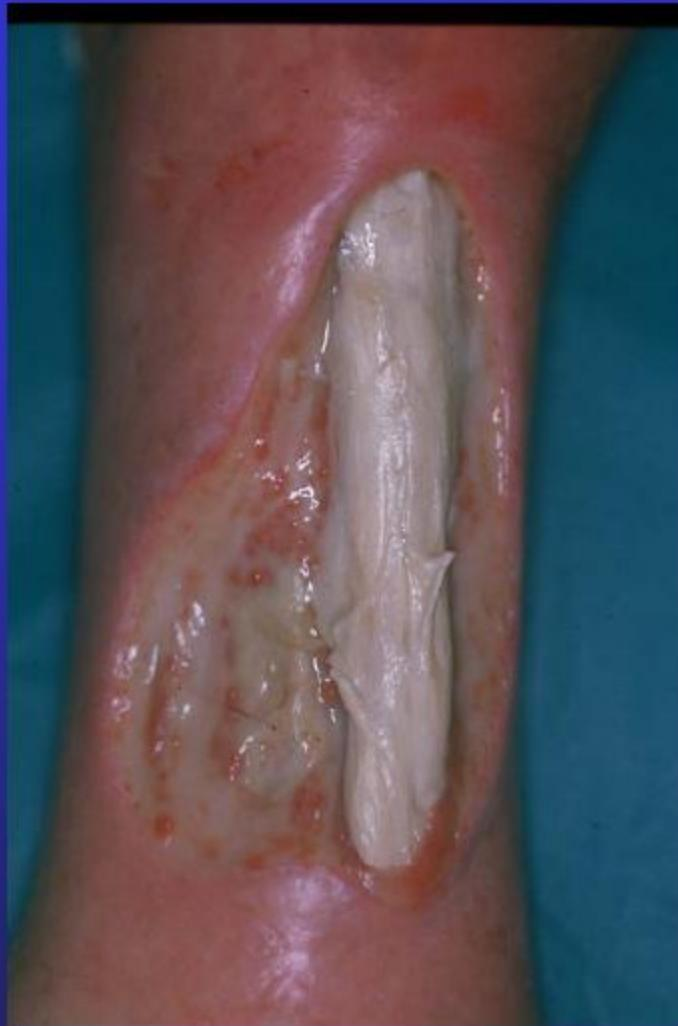

baseline



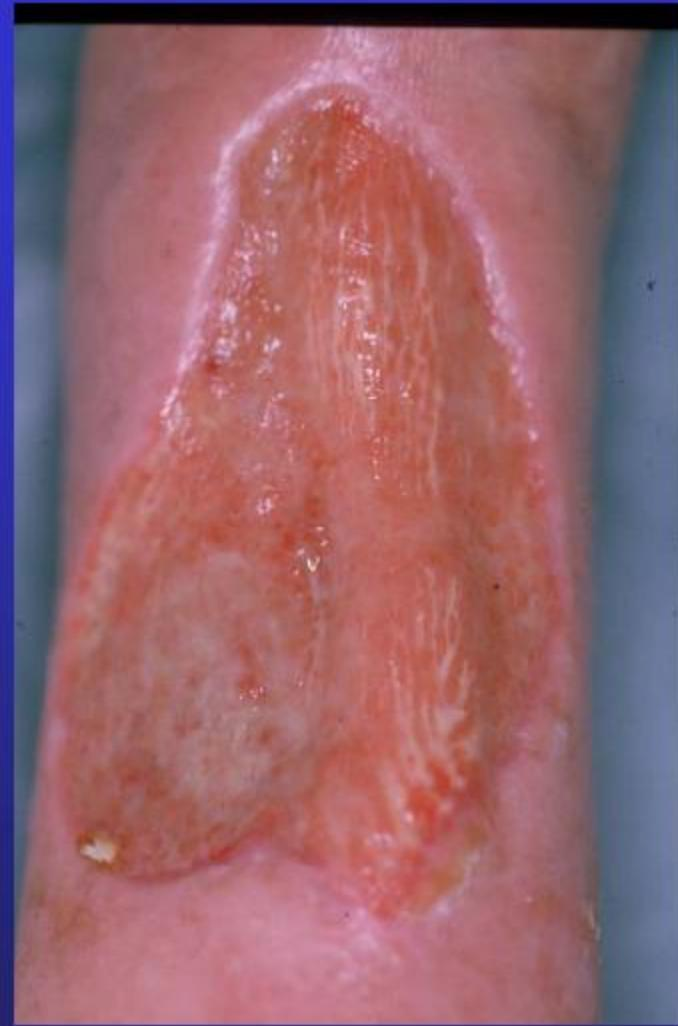

after 32 days

Collagen spray

Clinical cases

Partial thickness burn



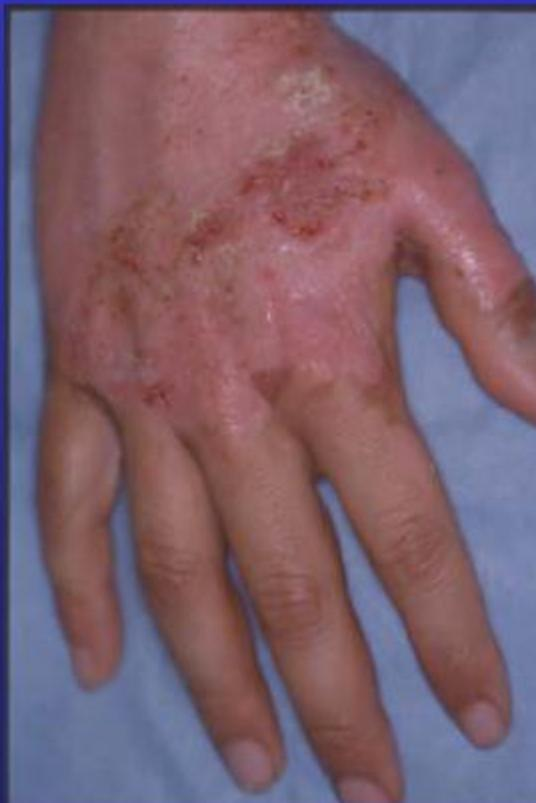

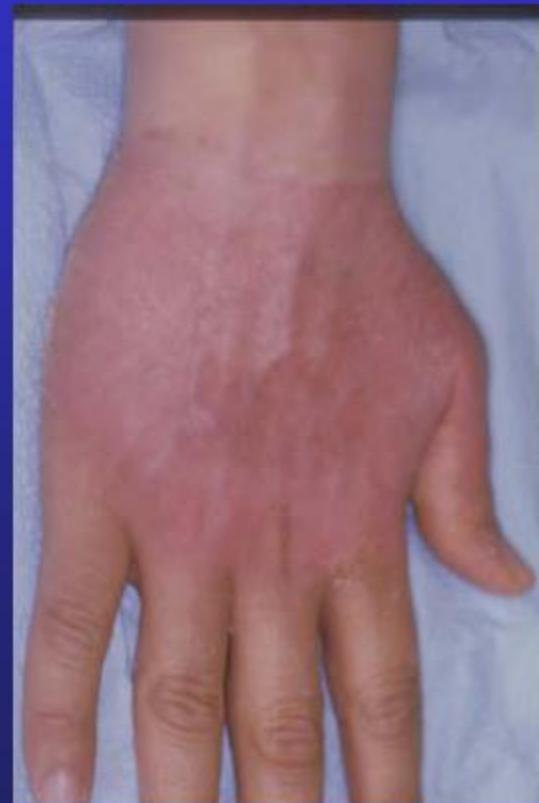

Traumatic Ulcer



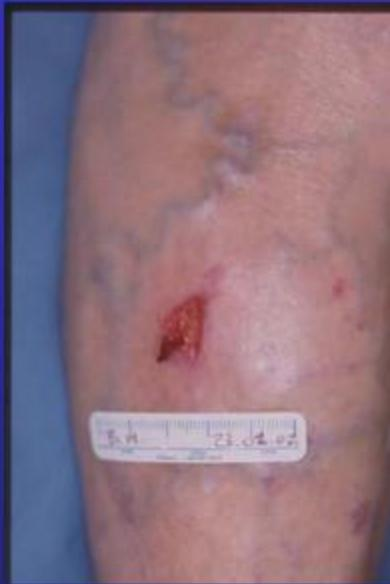

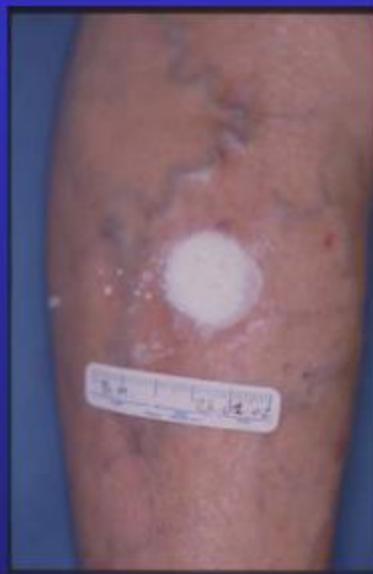

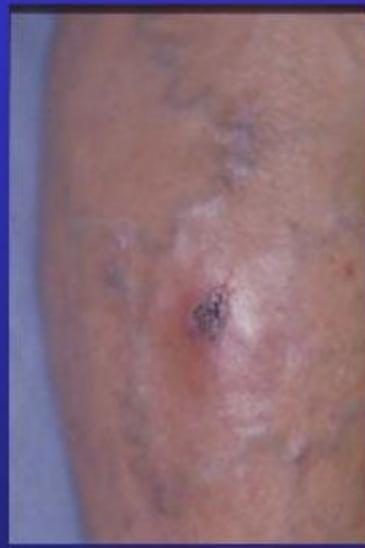

Traumatic wound



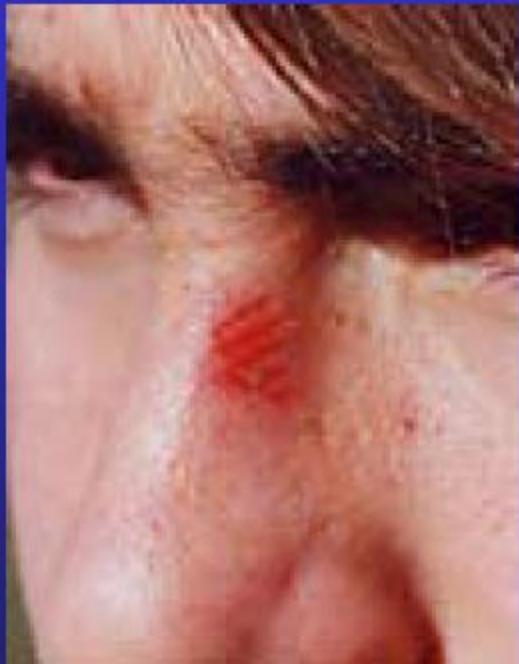

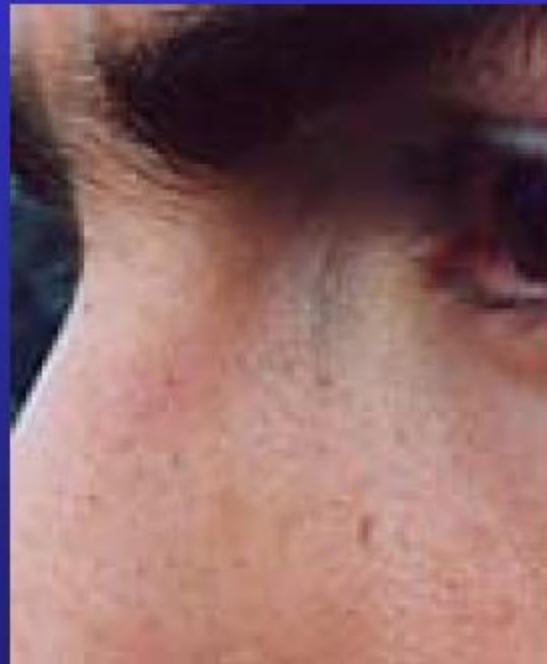

Partial thickness burn



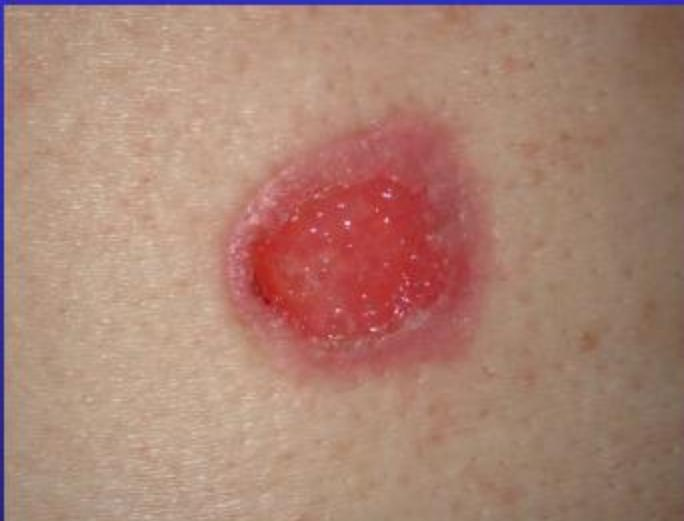

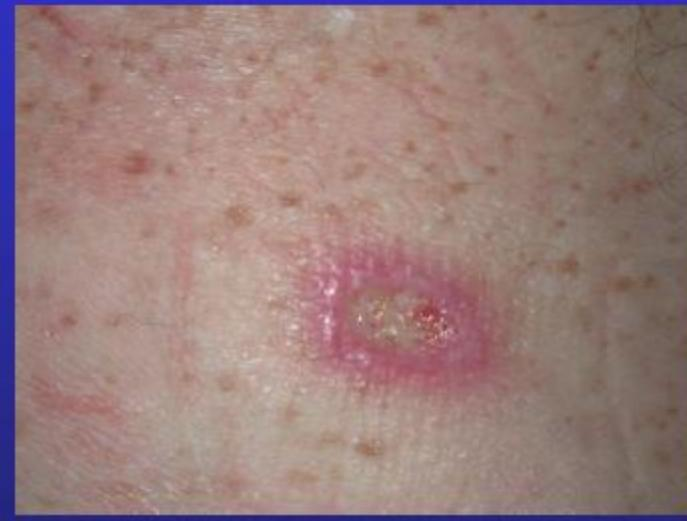

Diabetic foot ulcer

