



Sorelex
ZJEDNODUŠTE HOJENÍ



Case I - Diabetic foot

Patient I: Female, 78 years old, leg ulcer, cardiac ischemia, chronic obstructive pulmonary disease, lower limb ischemies



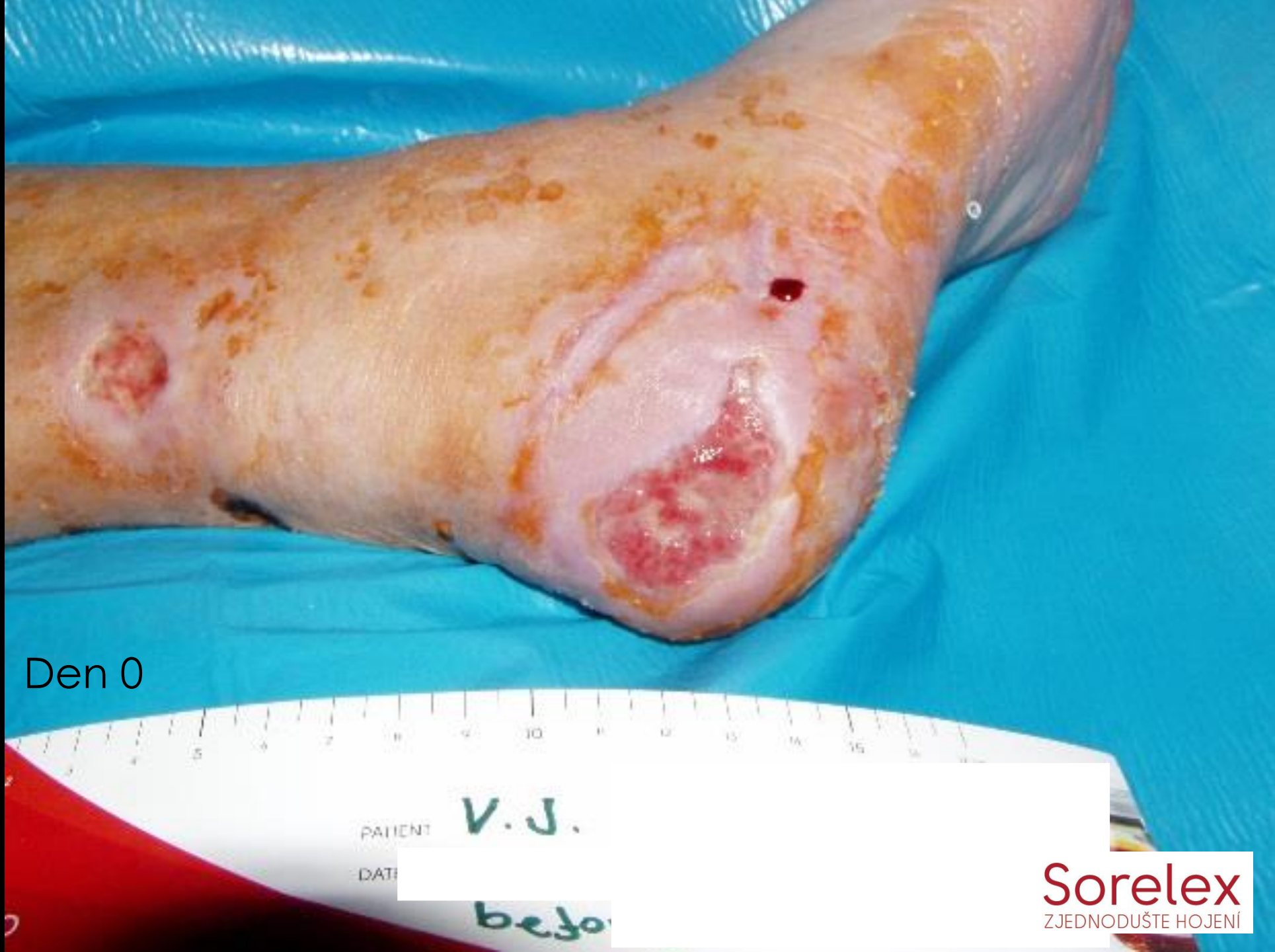

Den 0

PATIENT

V. J.

DATE

before

Sorelex
ZJEDNODUŠTE HOJENÍ



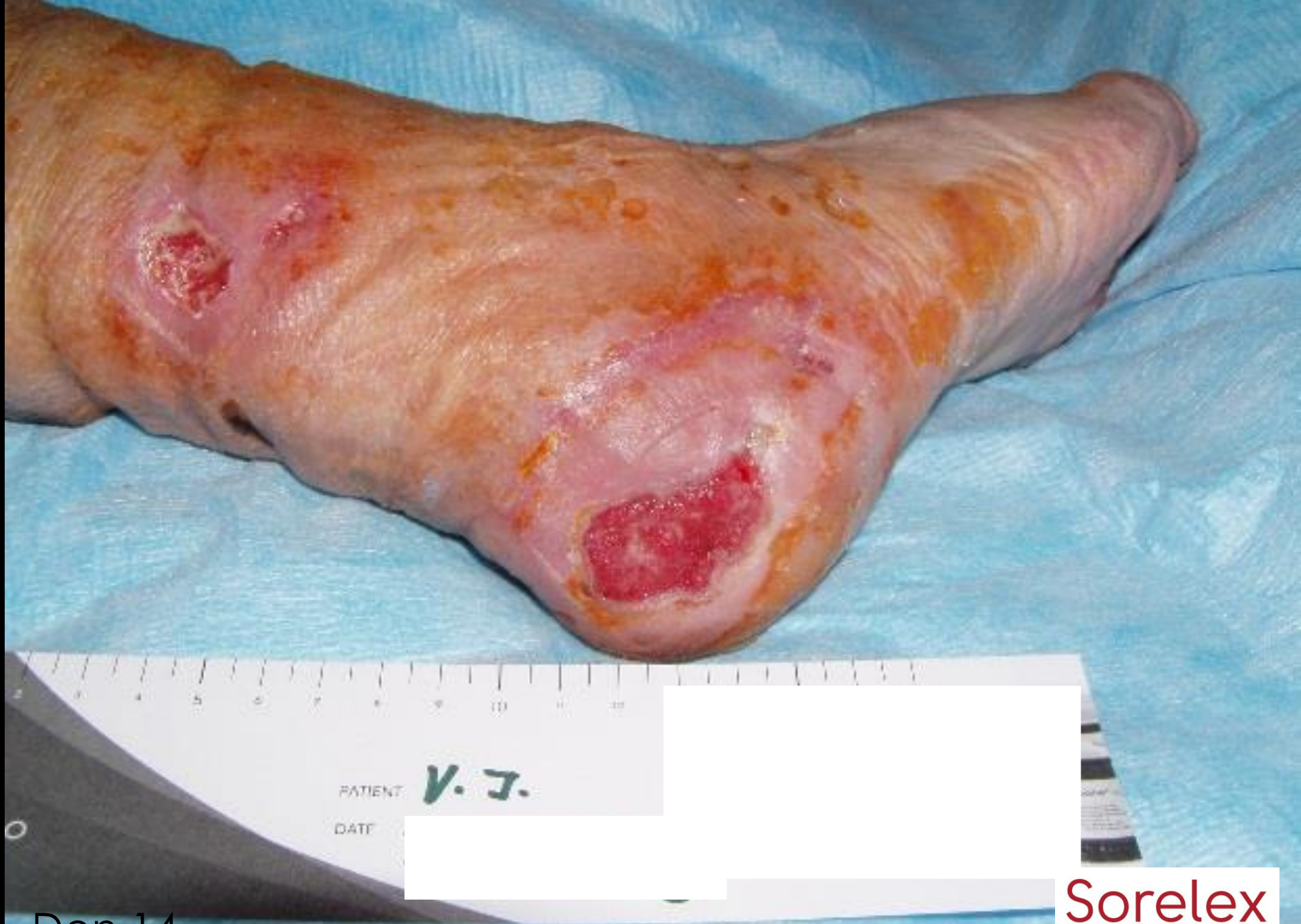

Den 14

Sorelex
ZJEDNODUŠTE HOJENÍ



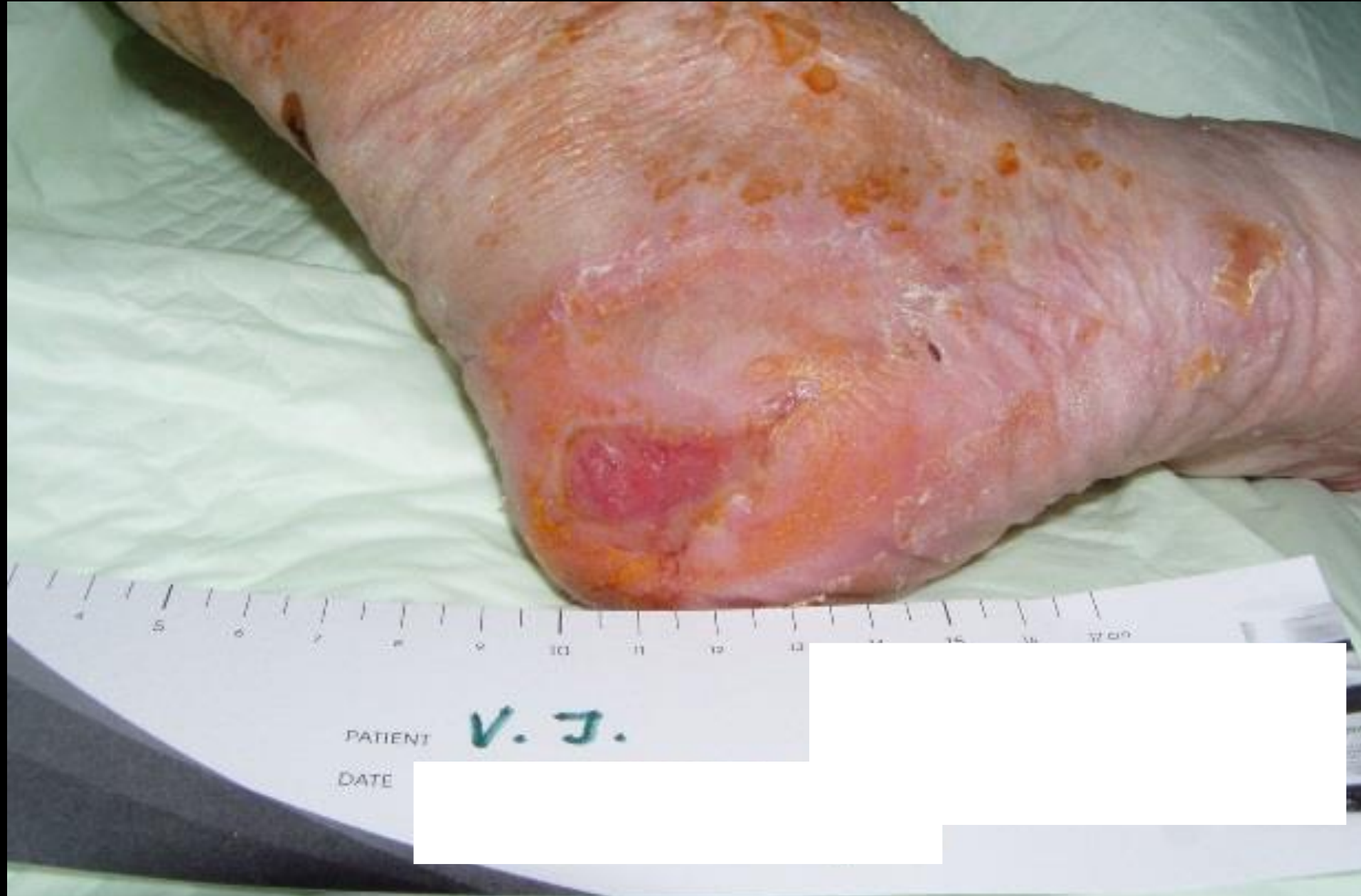

Den 28



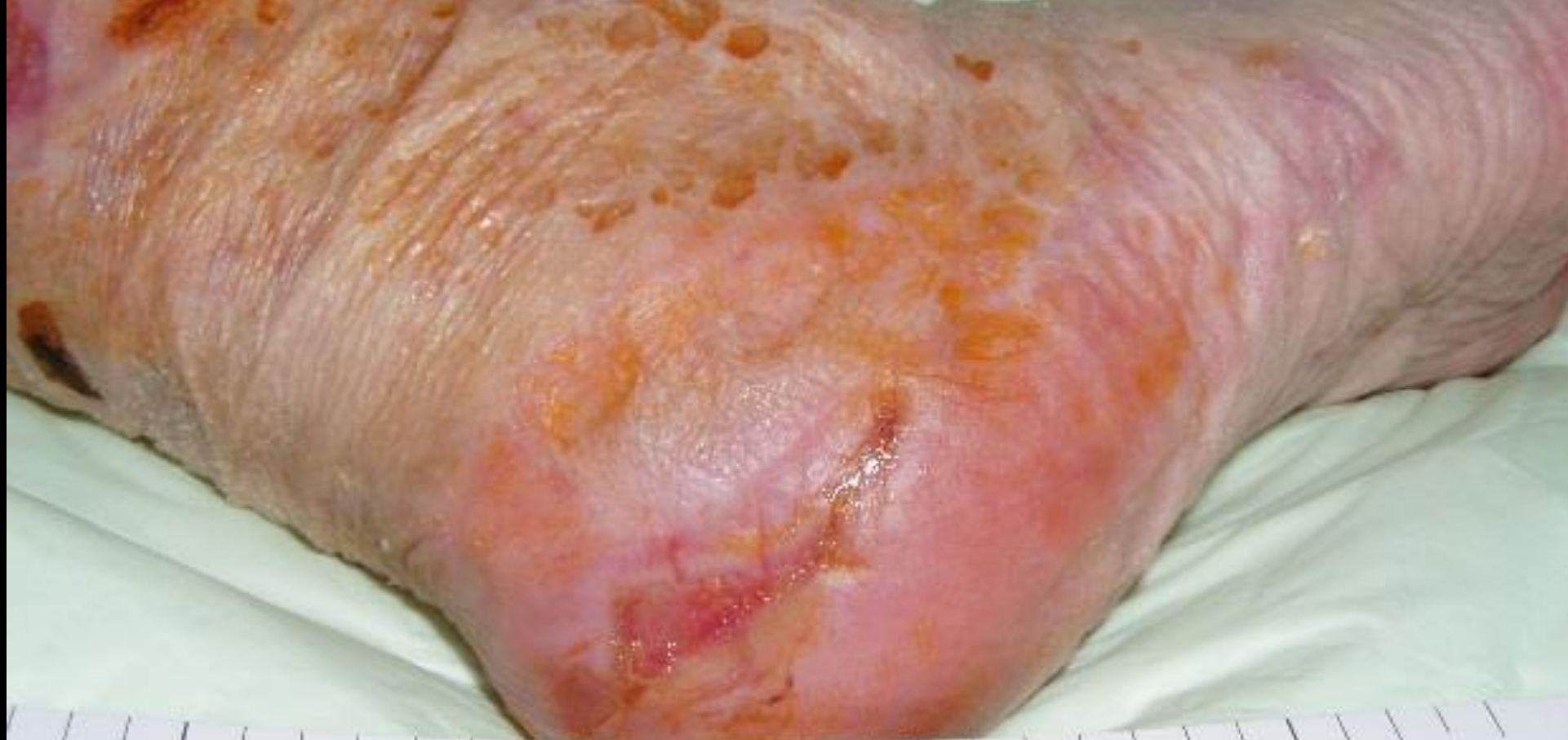

Den 56

PATIENT

V. J.

Sorelex
ZJEDNODUŠTE HOJENÍ

Case II - Diabetic Foot

Patient II: non-healing diabetic ulcer after amputation of the 4th and 5th toes, later amputation necessity also 3rd and 2nd toes

Den 0



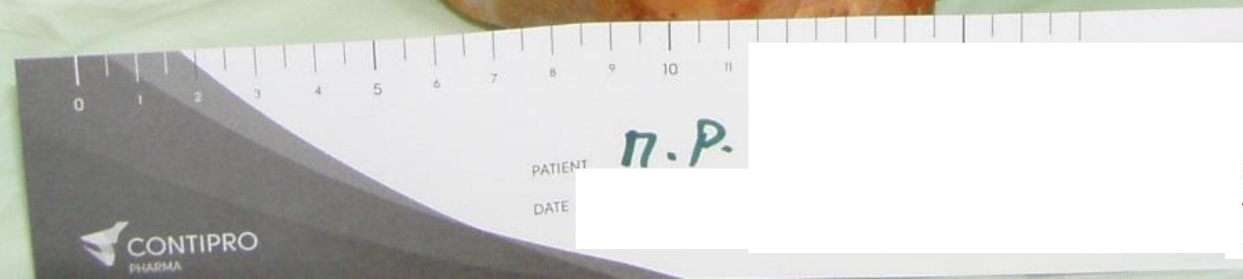

Sorelex
ZJEDNODUŠTE HOJENÍ



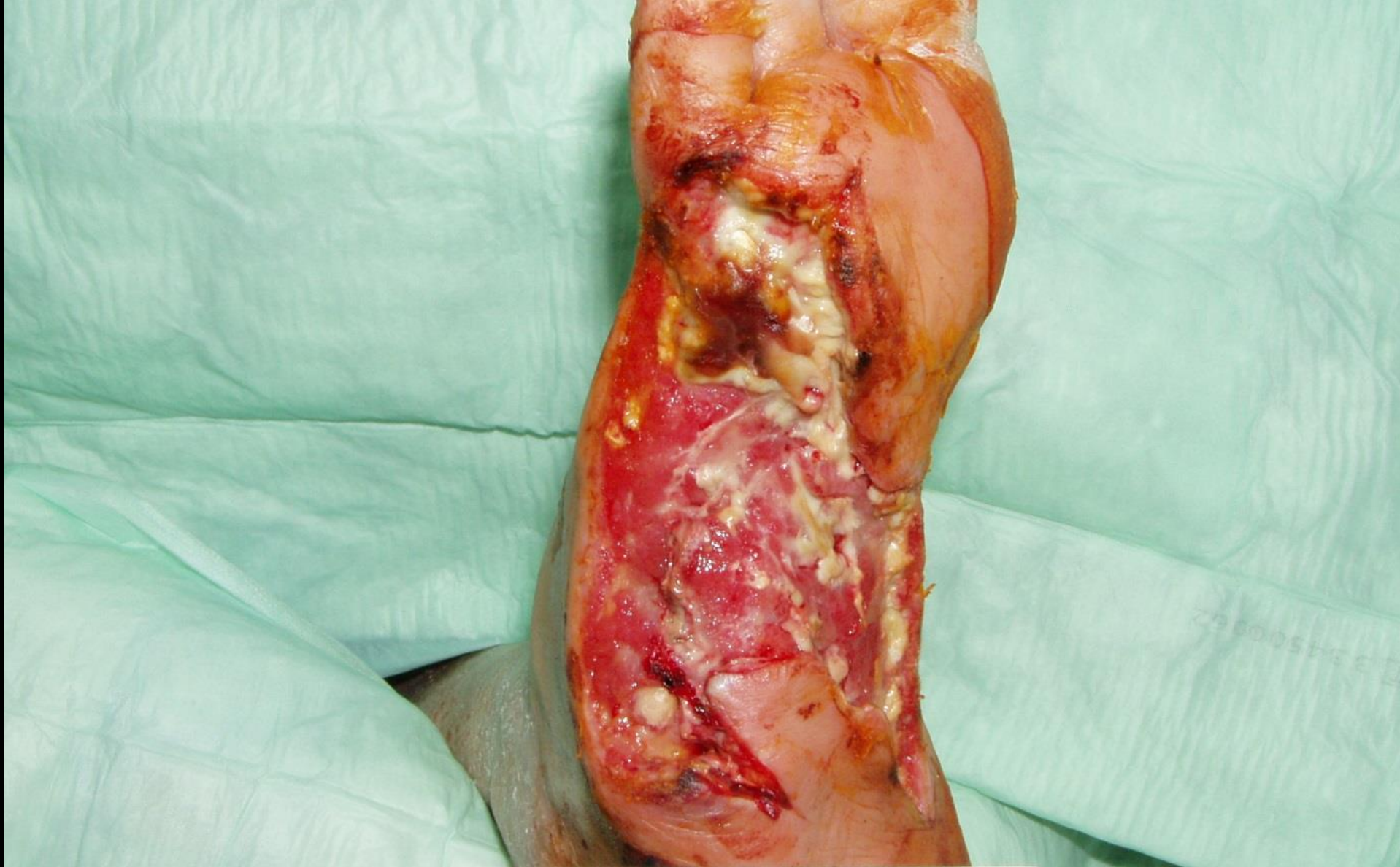

Den 12

PATIENT

M.P.

Sorelex
ZJEDNODUŠTE HOJENÍ



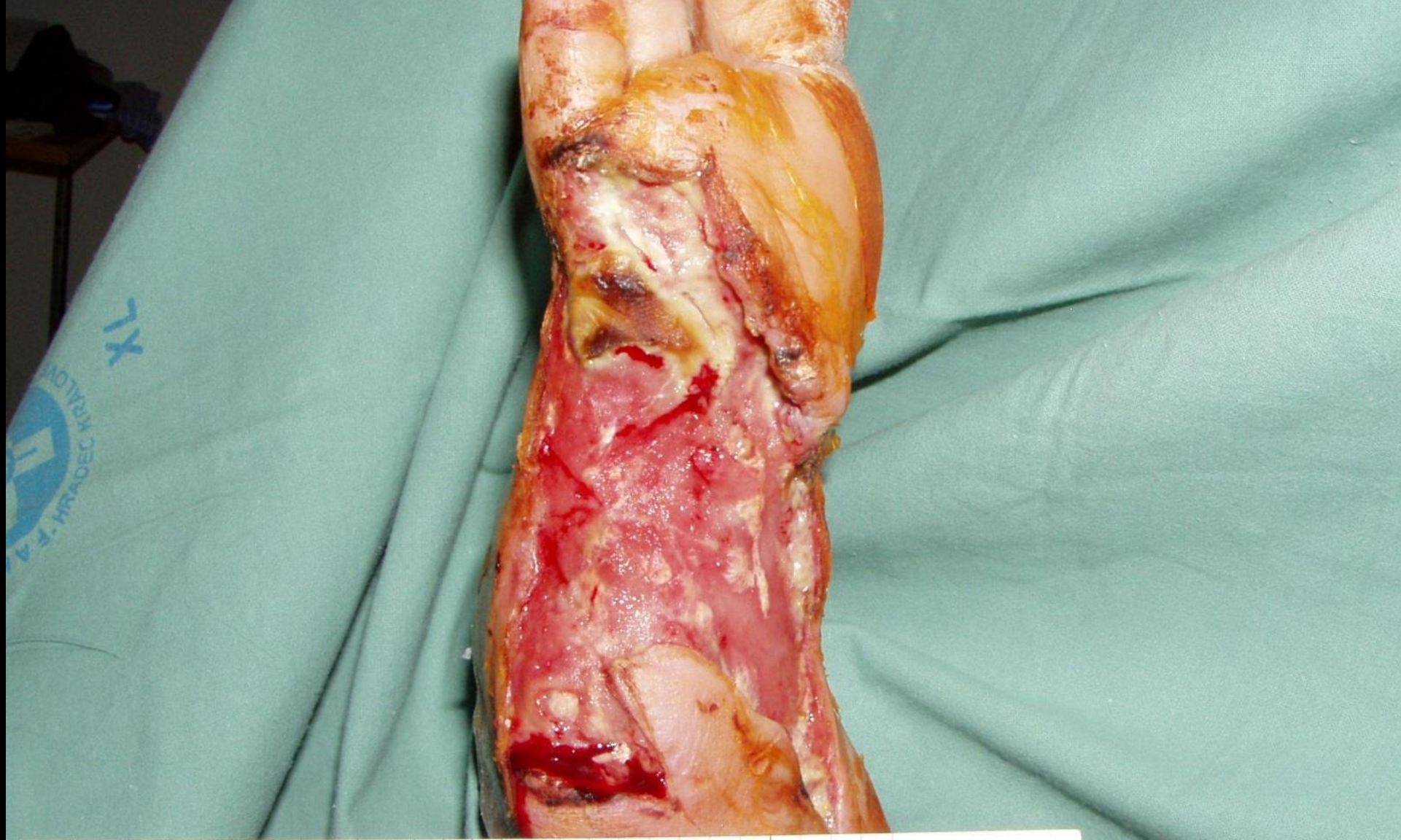

2 3 4 5 6 7 8 9 10 11 12 13 14 15 16 17 cm

Den 21

PATIENT **M.P.**

DATE



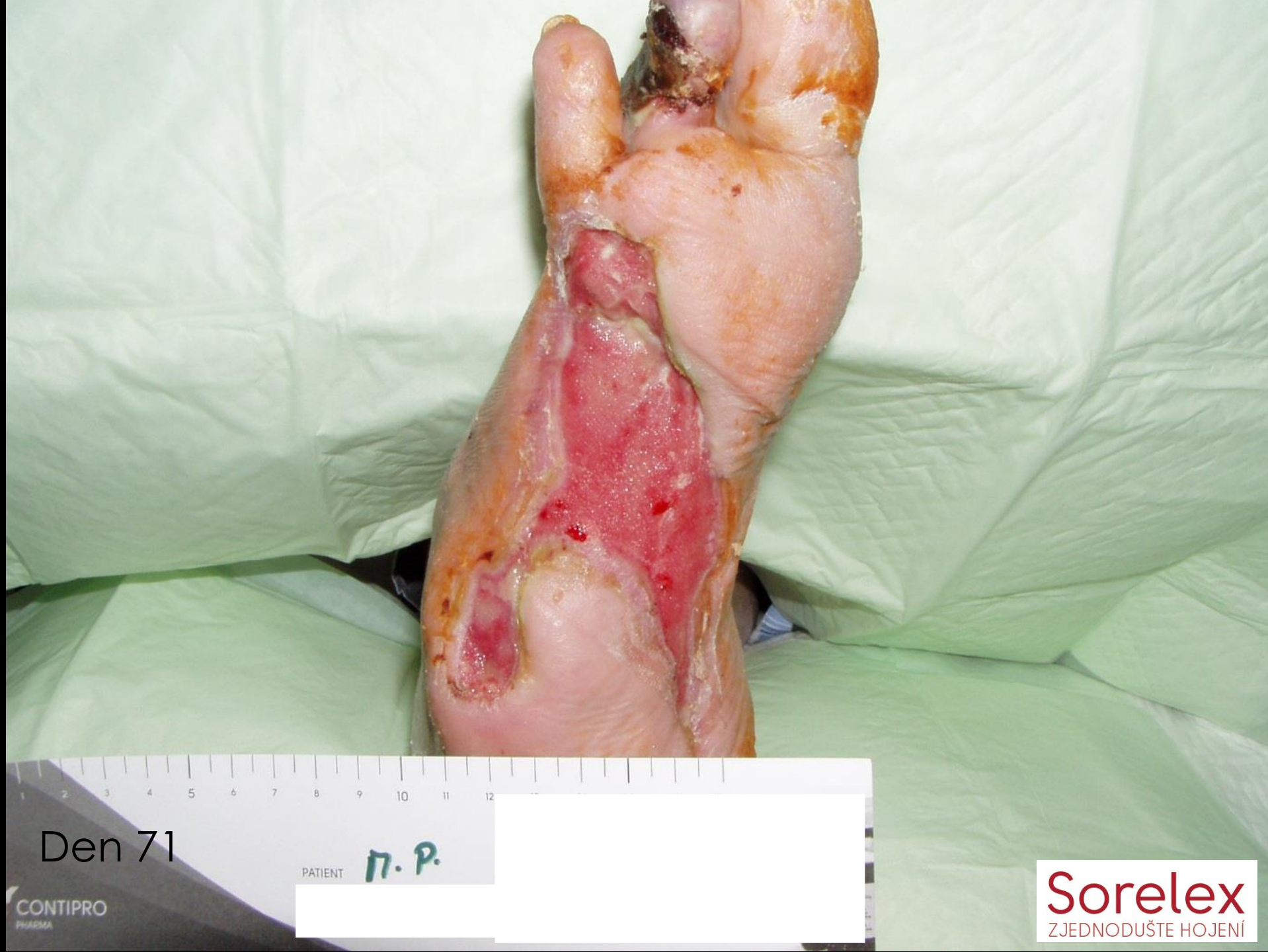

Den 71

PATIENT

n. P.

CONTIPRO
PHARMA

Sorelex
ZJEDNODUŠTE HOJENÍ



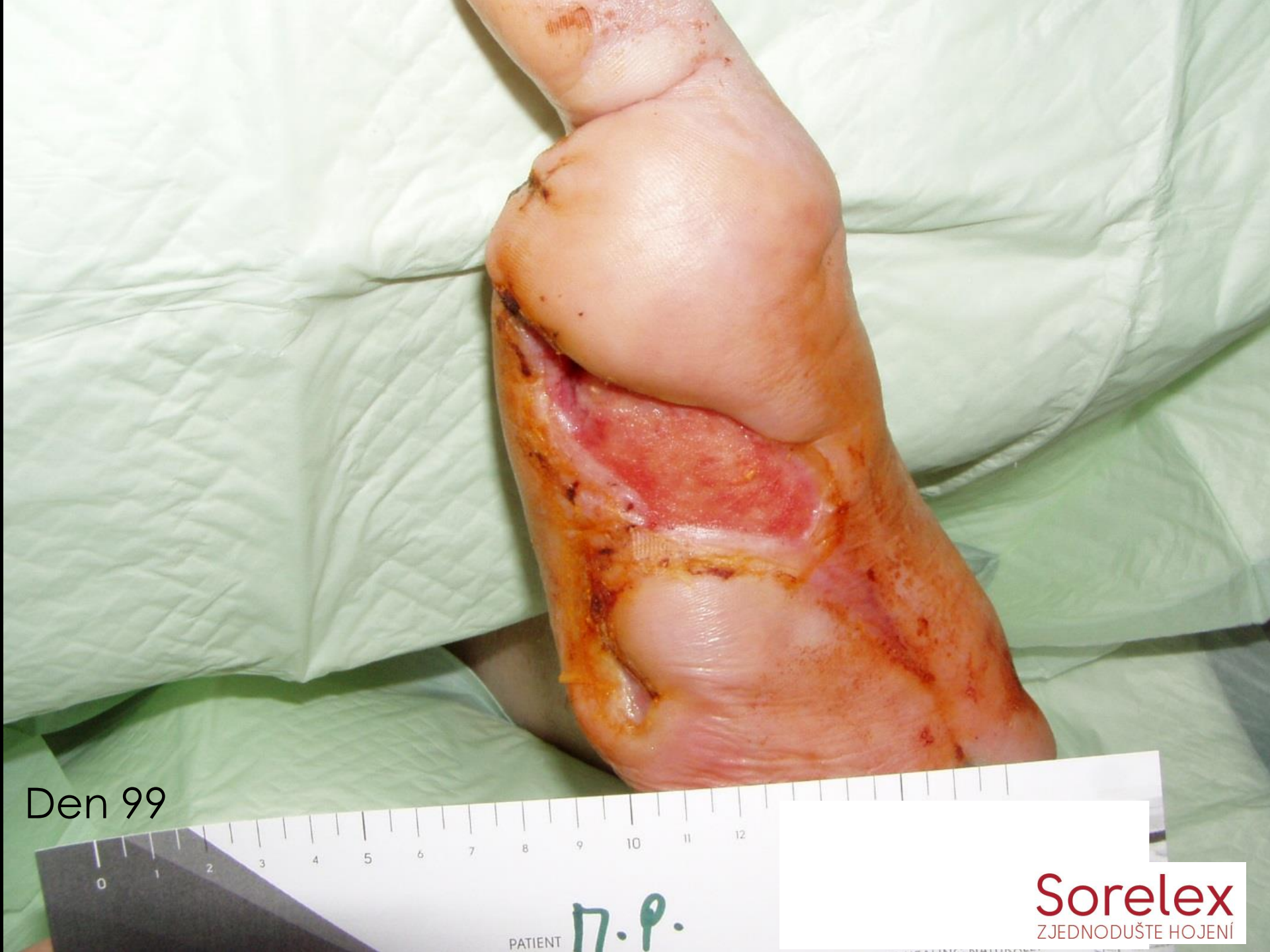

Den 99

PATIENT

17.9.

Sorelex
ZJEDNODUŠTE HOJENÍ



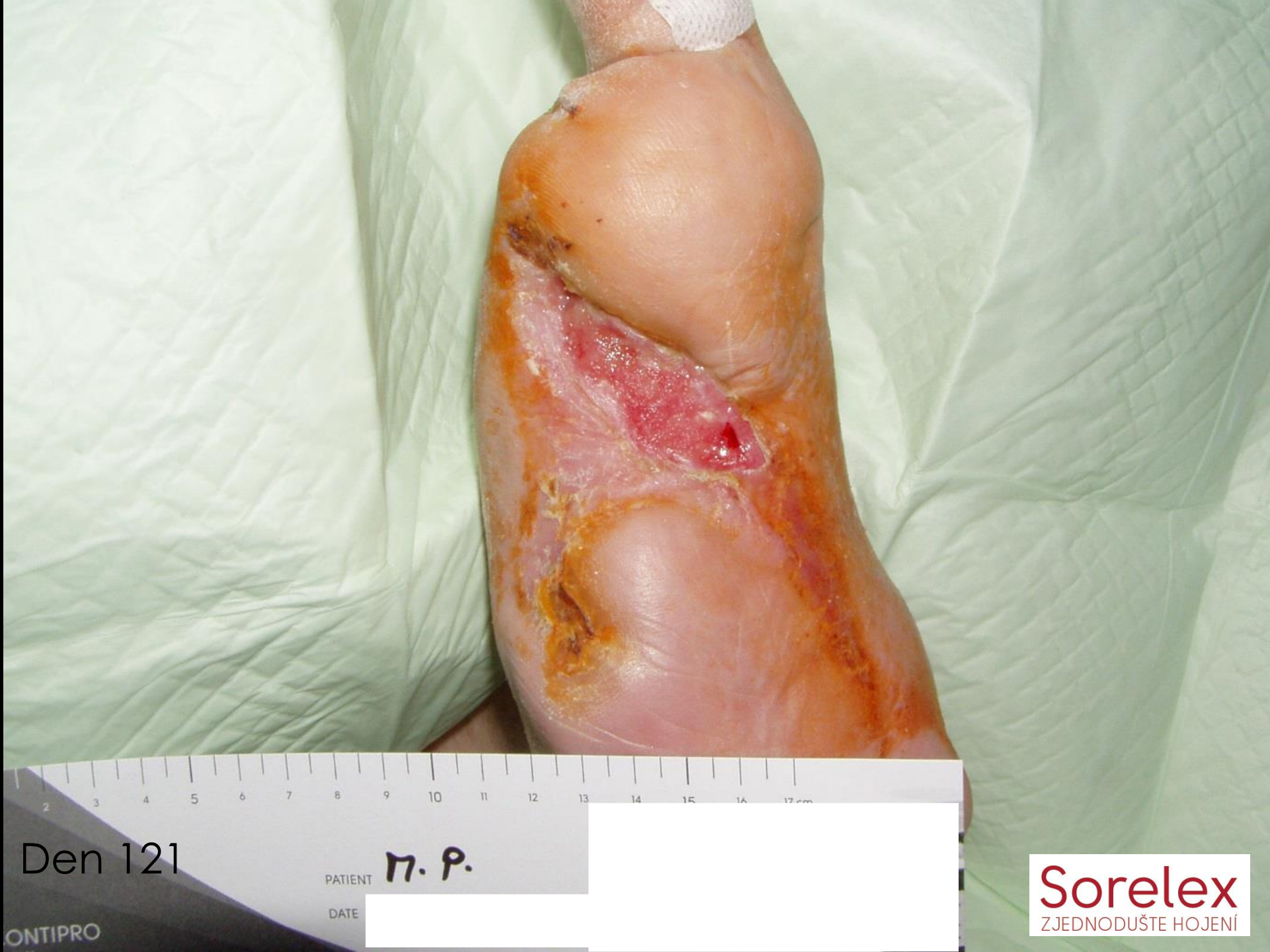

Den 121

PATIENT **M. P.**
DATE

ONTIPRO

Sorelex
ZJEDNODUŠTE HOJENÍ

Case III - Leg ulcer

Patient III: female, F.H., patient suffering from chronic venous insufficiency, upper leg ulcer treated for 3 years without result



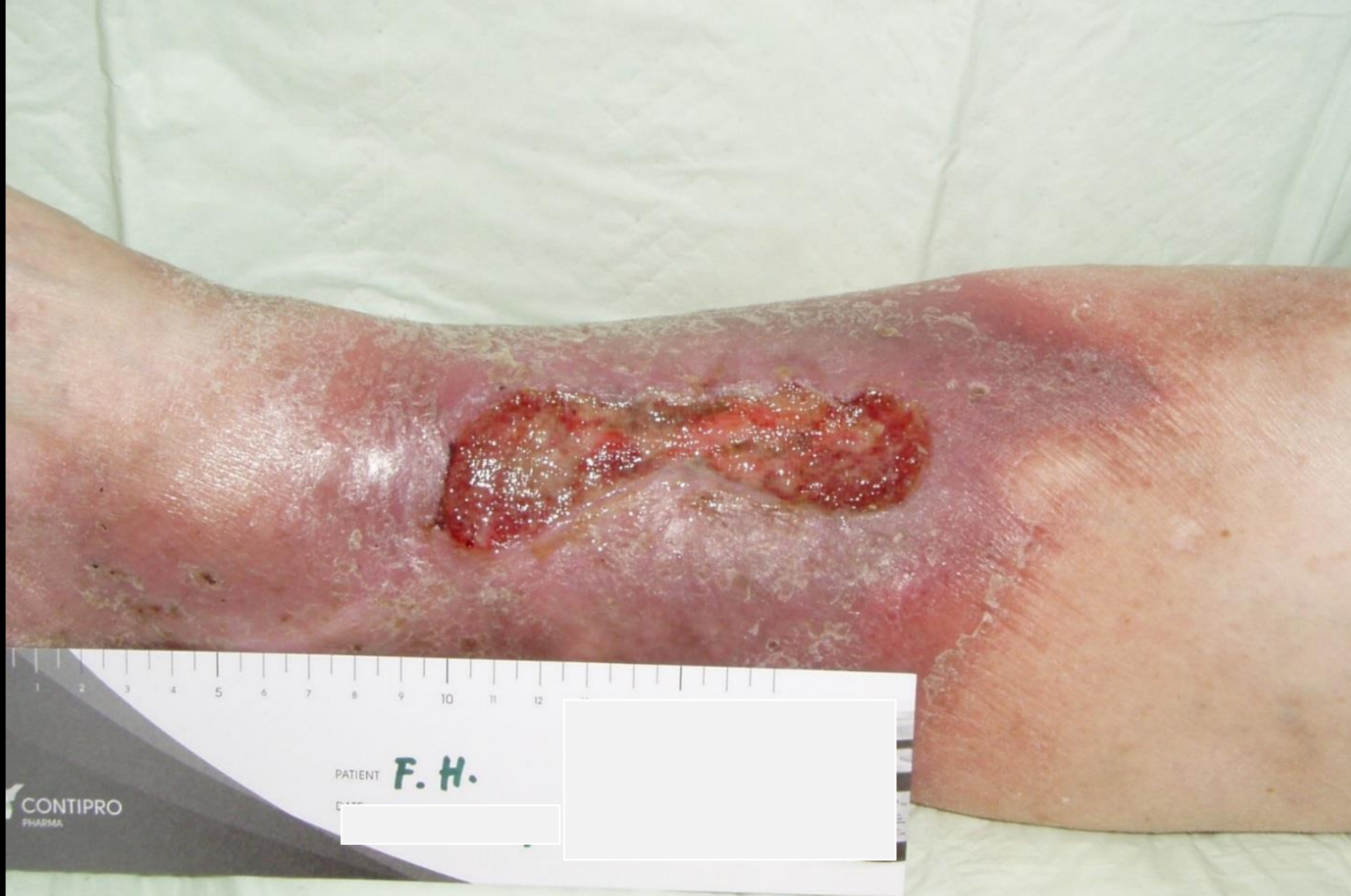

Den 0

Sorelex
ZJEDNODUŠTE HOJENÍ

Den 17

  **CONTIPRO**
PHARMA

PATIENT
DATE

F. H.

Sorelex
ZJEDNODUŠTE HOJENÍ

Den 42

PATIENT **F. H.**

ONTIPRO
URMA

Sorelex
ZJEDNODUŠTE HOJENÍ

Den 62



 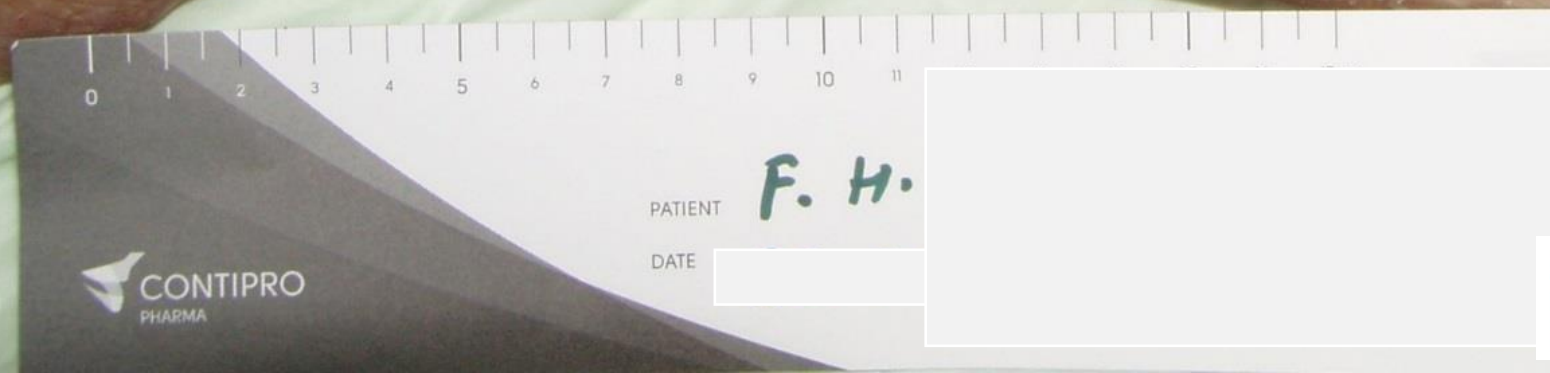  **CONTIPRO**
PHARMA

PATIENT

F. H.

DATE

Sorelex
ZJEDNODUŠTE HOJENÍ

Case IV - Leg ulcer

- Patient IV: Male, G.J., chronic ulcer ulcers for 20 years, where treatment with available methods failed, amputation of left leg over knee and right leg in tibia



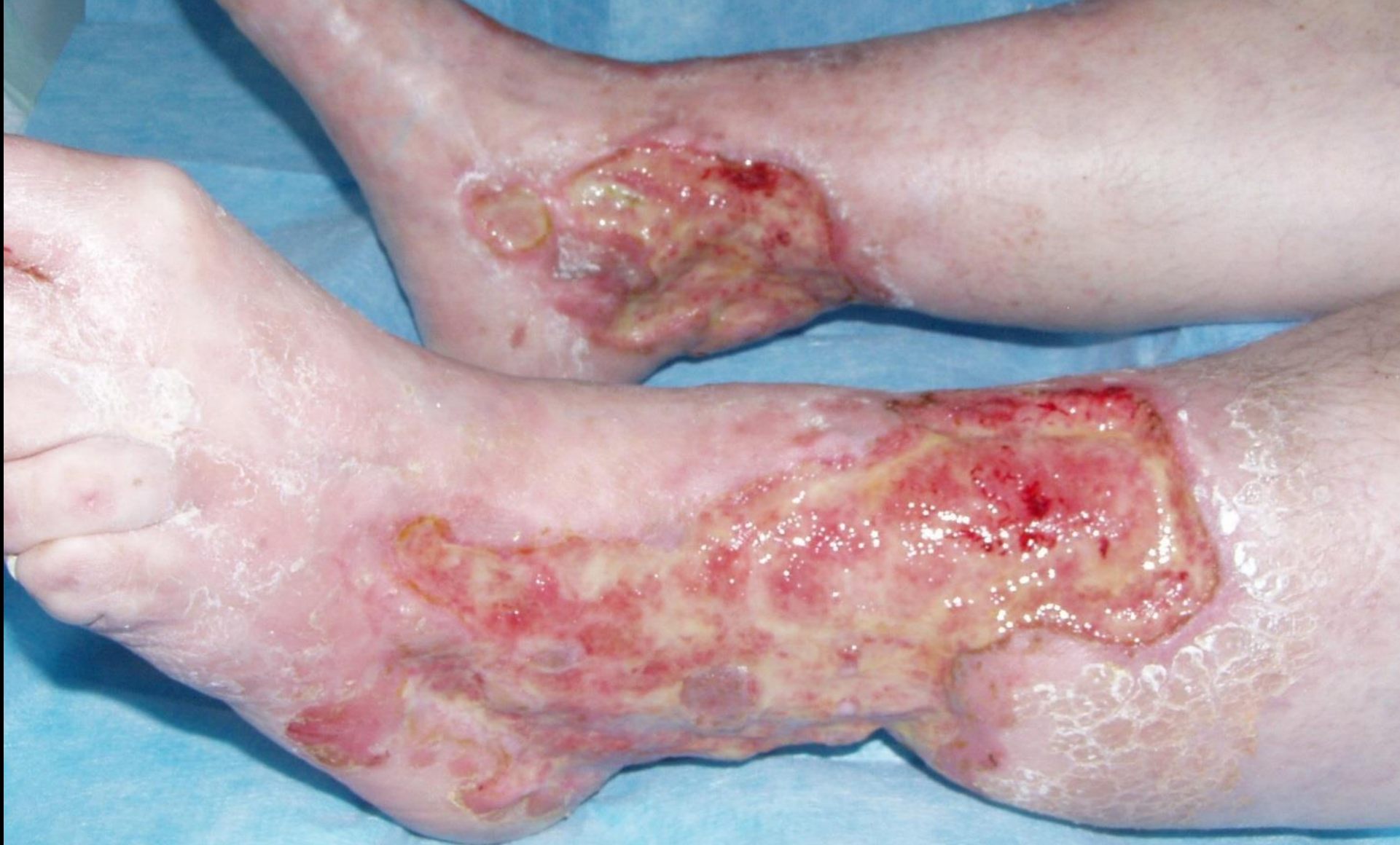

Den 0



Sorelex
ZJEDNODUŠTE HOJENÍ



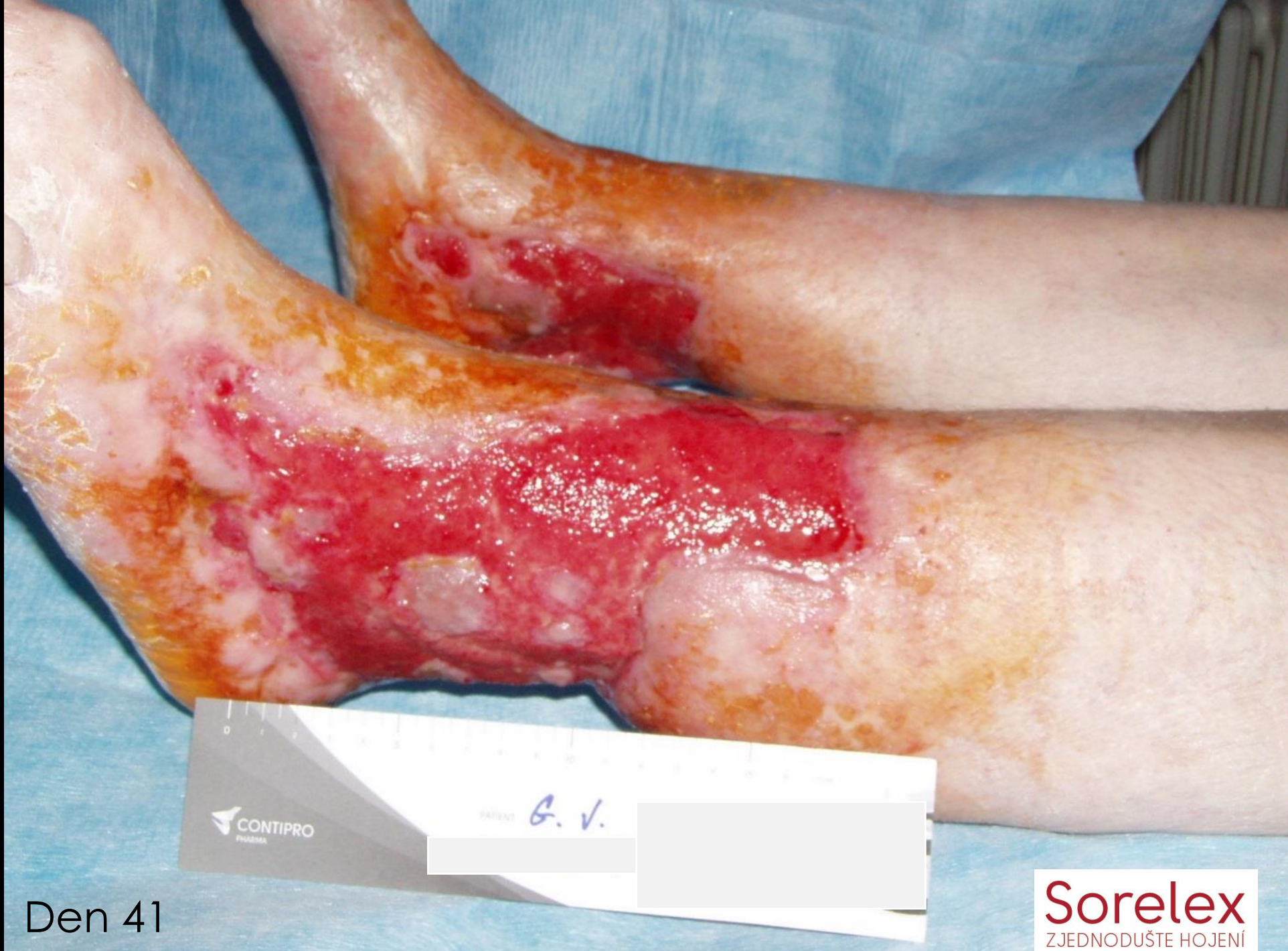

Den 41

Sorelex
ZJEDNODUŠTE HOJENÍ



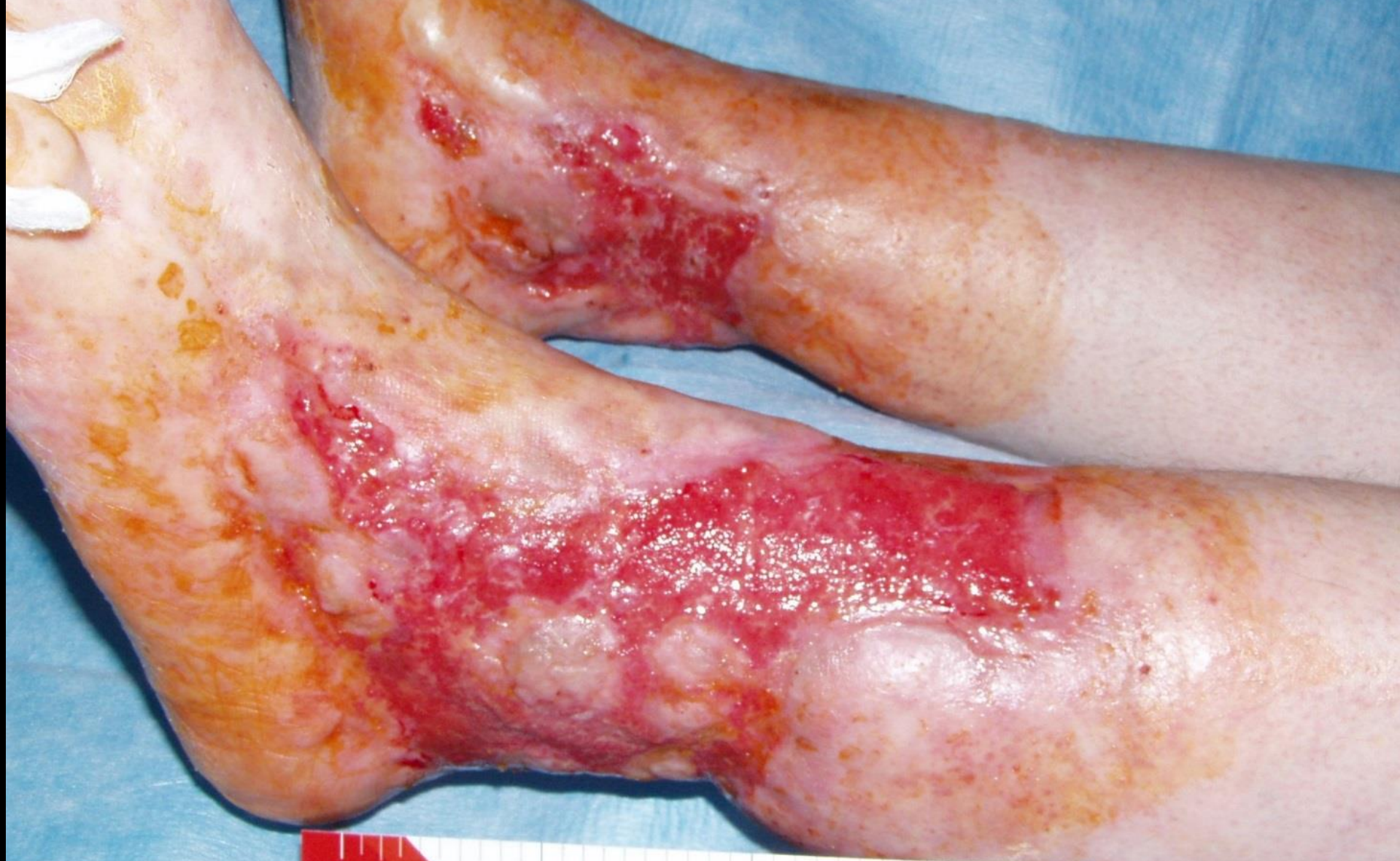

Den 71



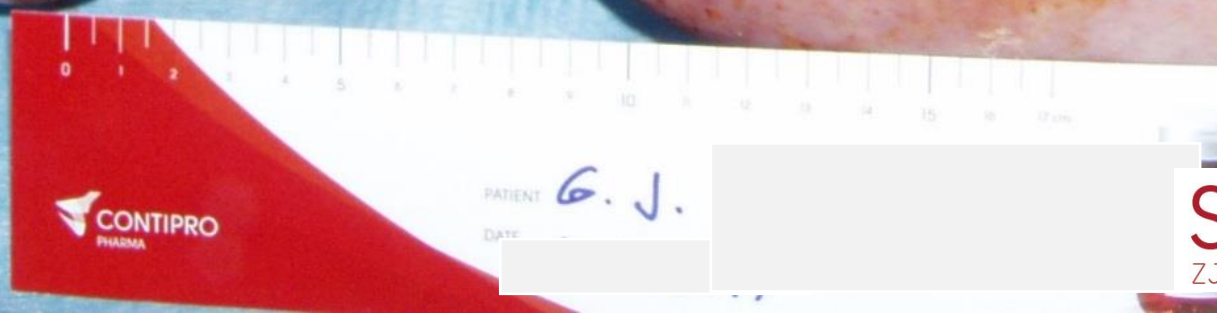

Sorelex
ZJEDNODUŠTE HOJENÍ



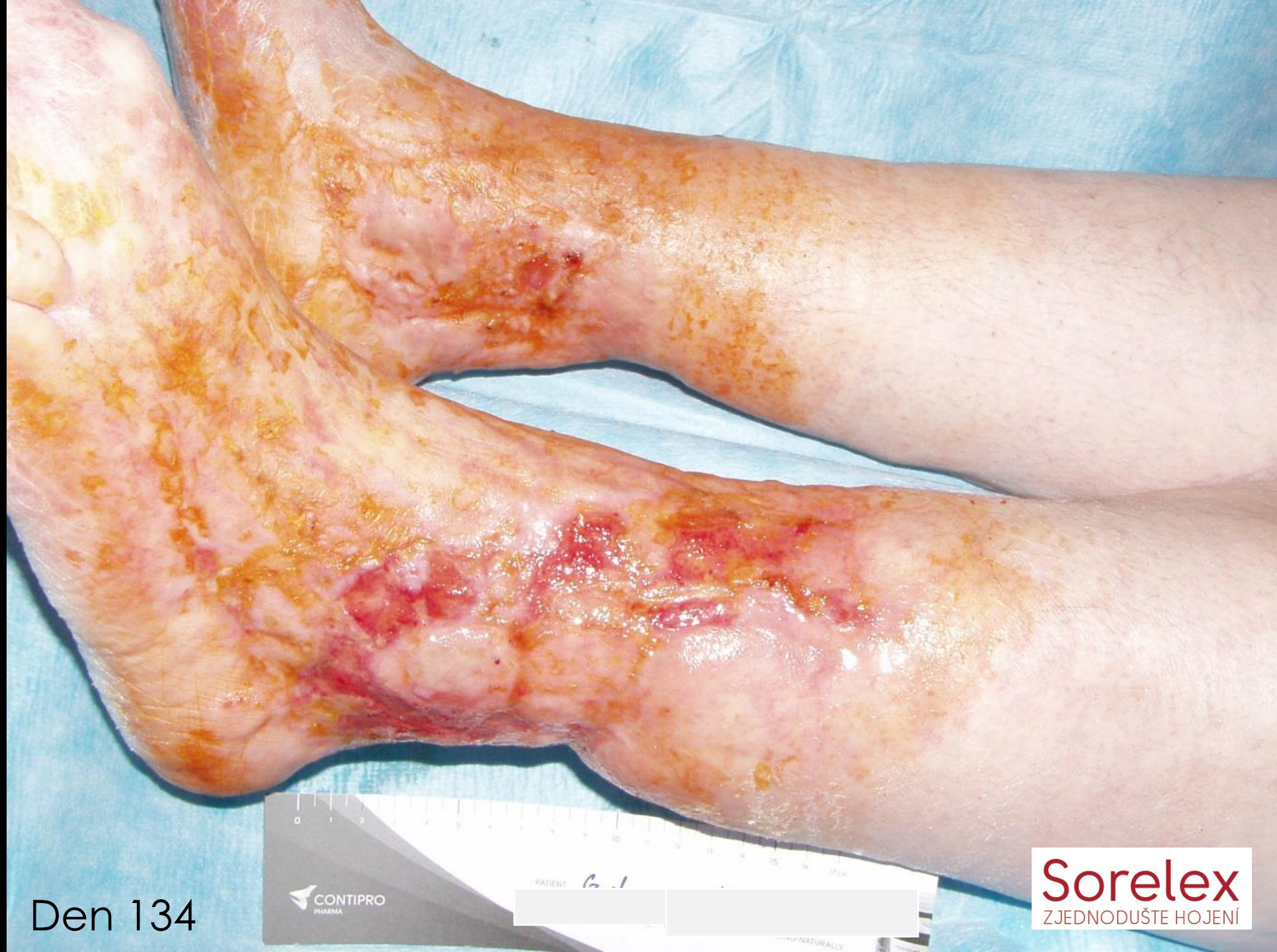

Den 134

CONTIPRO
PHARMA

PATIENT 6-1

Sorelex
ZJEDNODUŠTE HOJENÍ



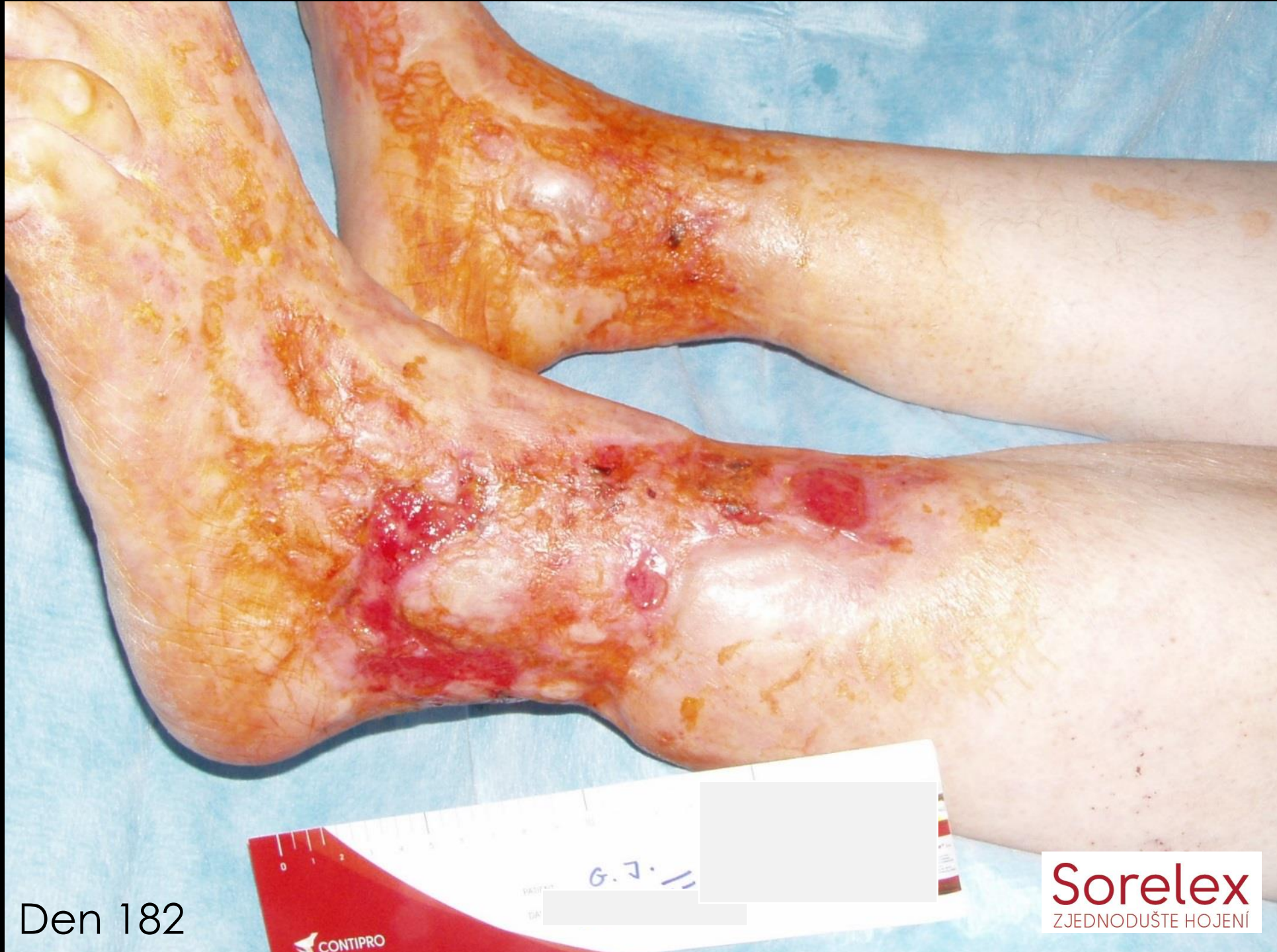

Den 182

Sorelex
ZJEDNODUŠTE HOJENÍ

Case V - leg ulcer

Patient V: Male, 54 years old, smoker, venous biliary ulcer, Spinoza spinal canal, arterial hypertension, asthma, hypothyreosis, hypercholesterolemia



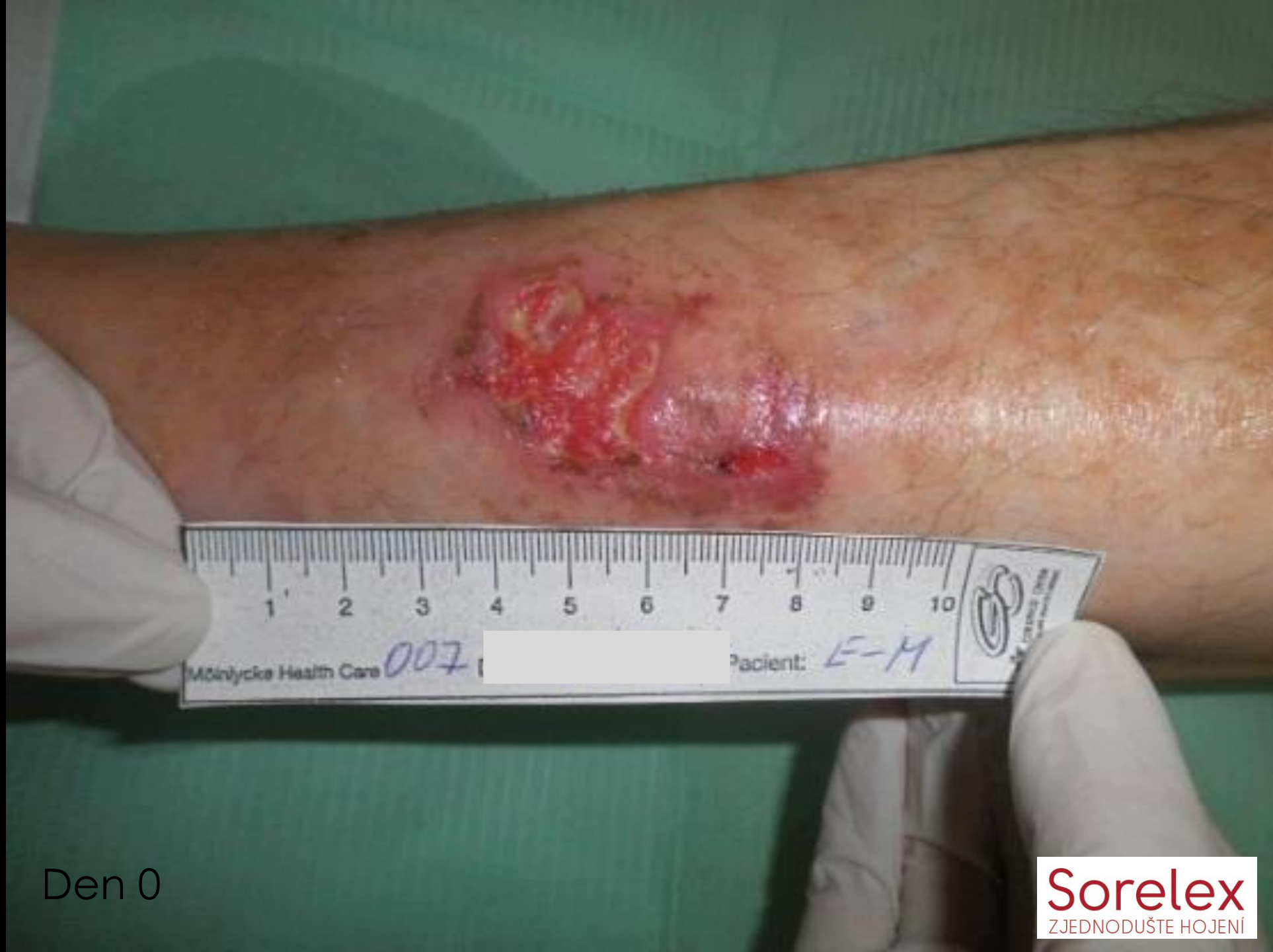

Den 0

Sorelex
ZJEDNODUŠTE HOJENÍ



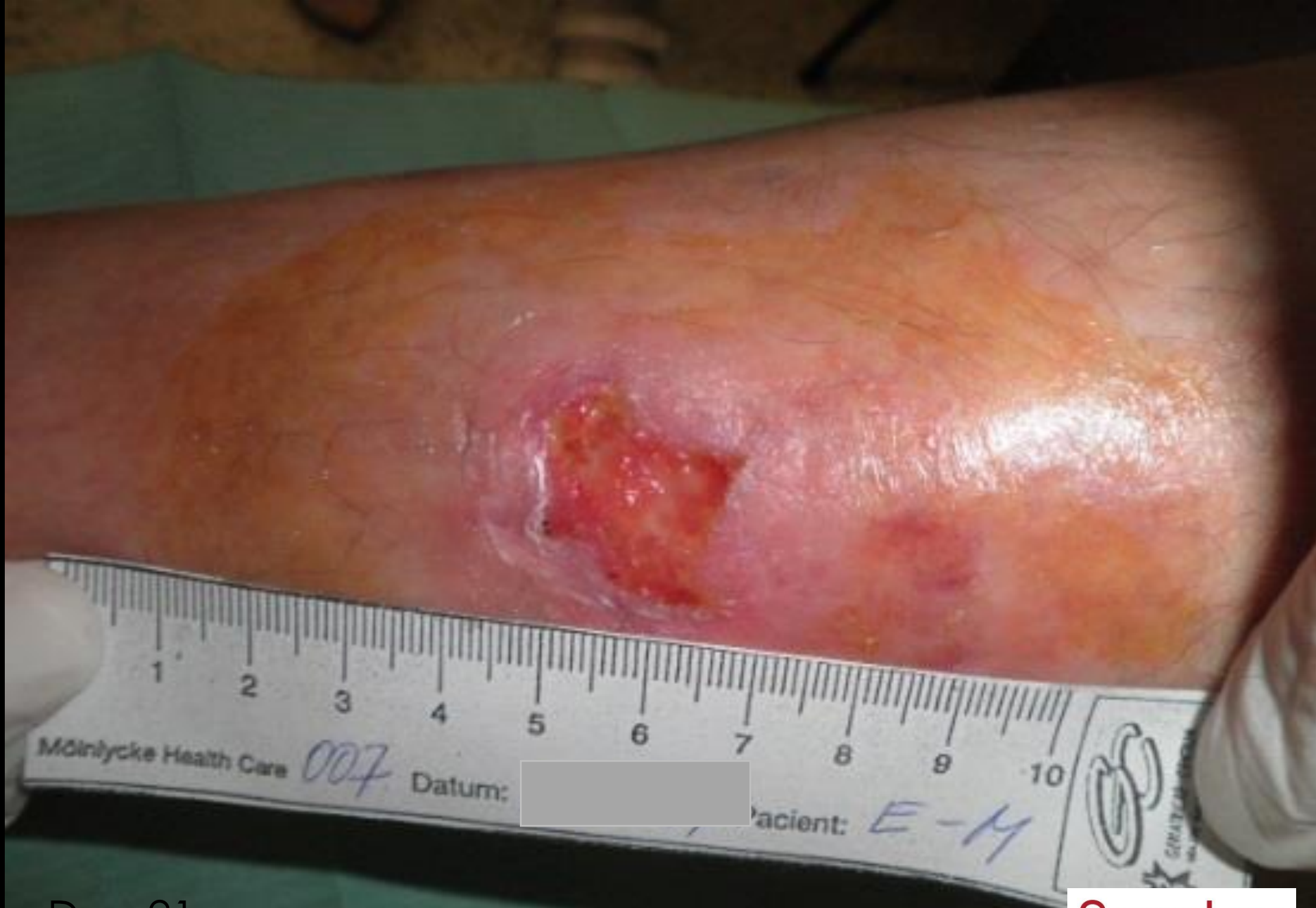

Den 21



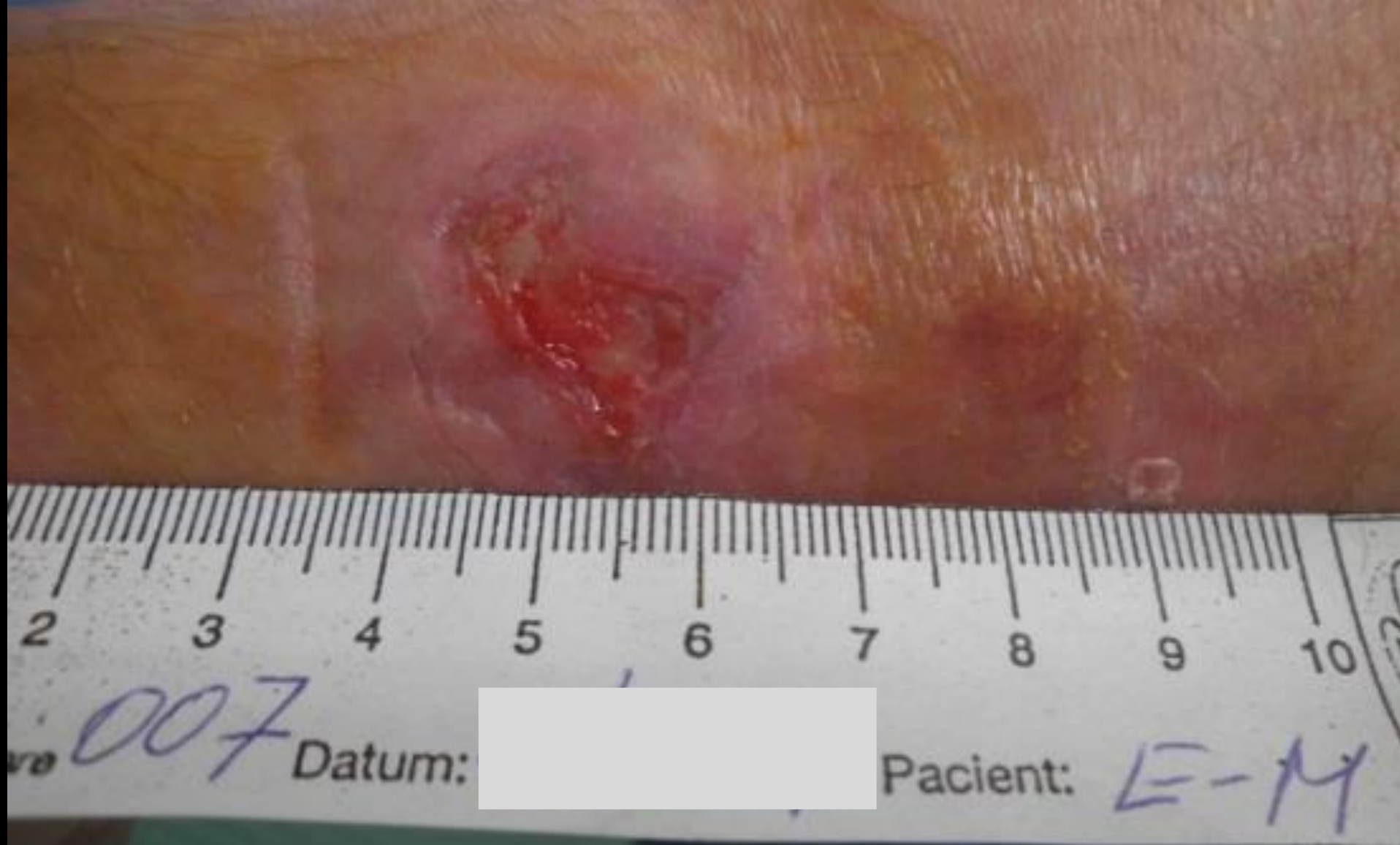

Den 28



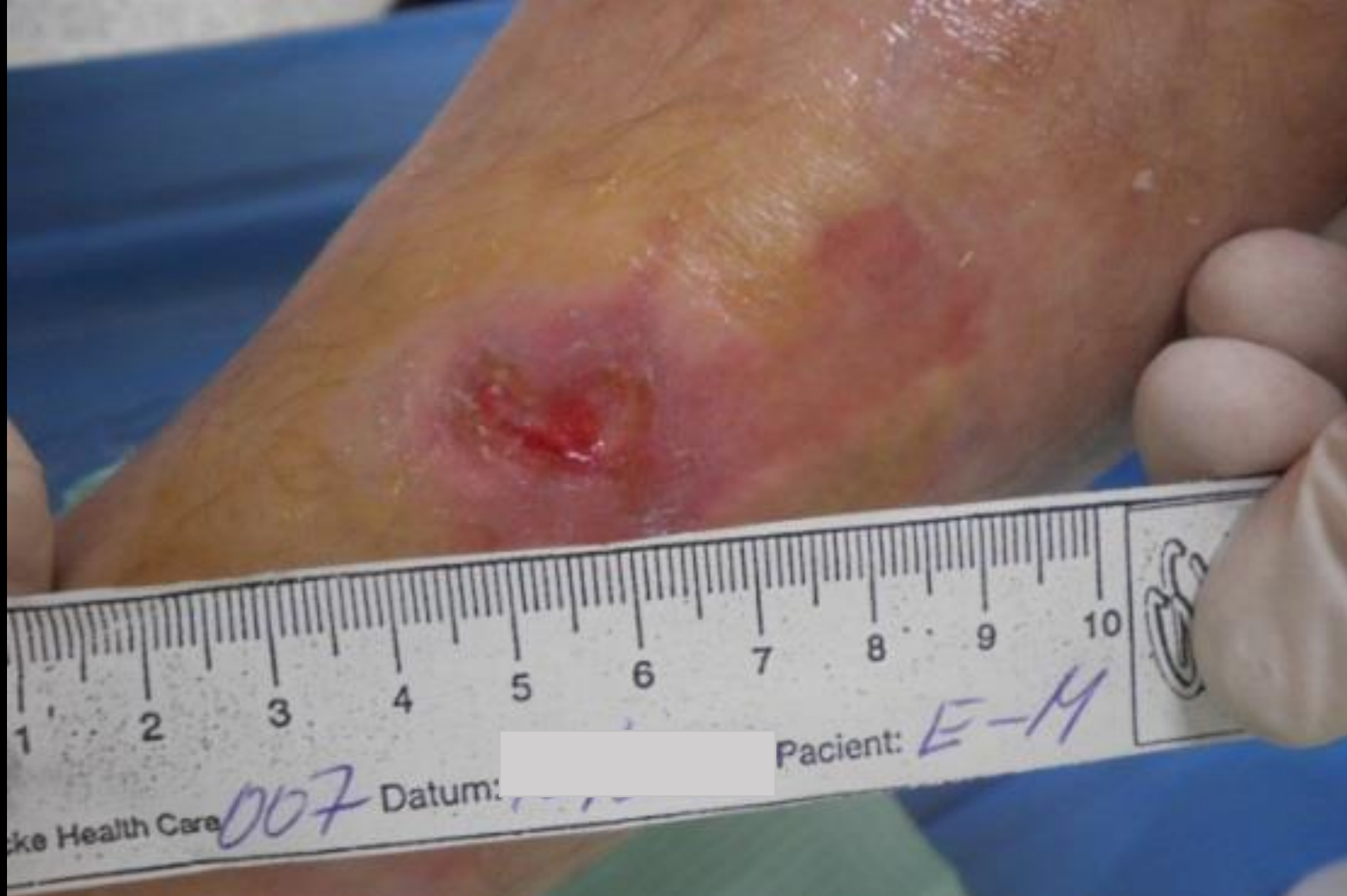

Den 35

Case VI - Leg ulcer

Patient VI: Female, S.M., smoker

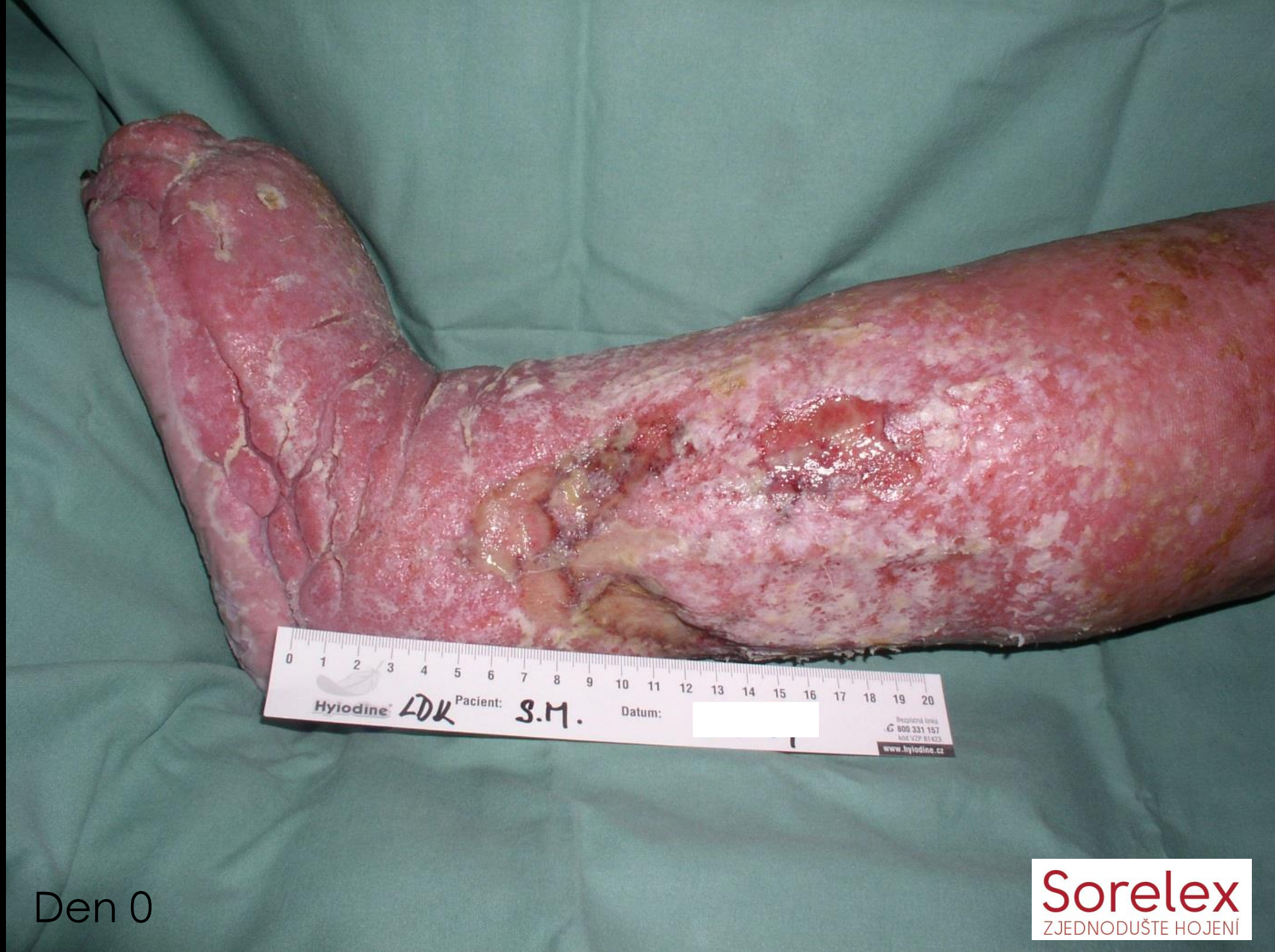

Den 0



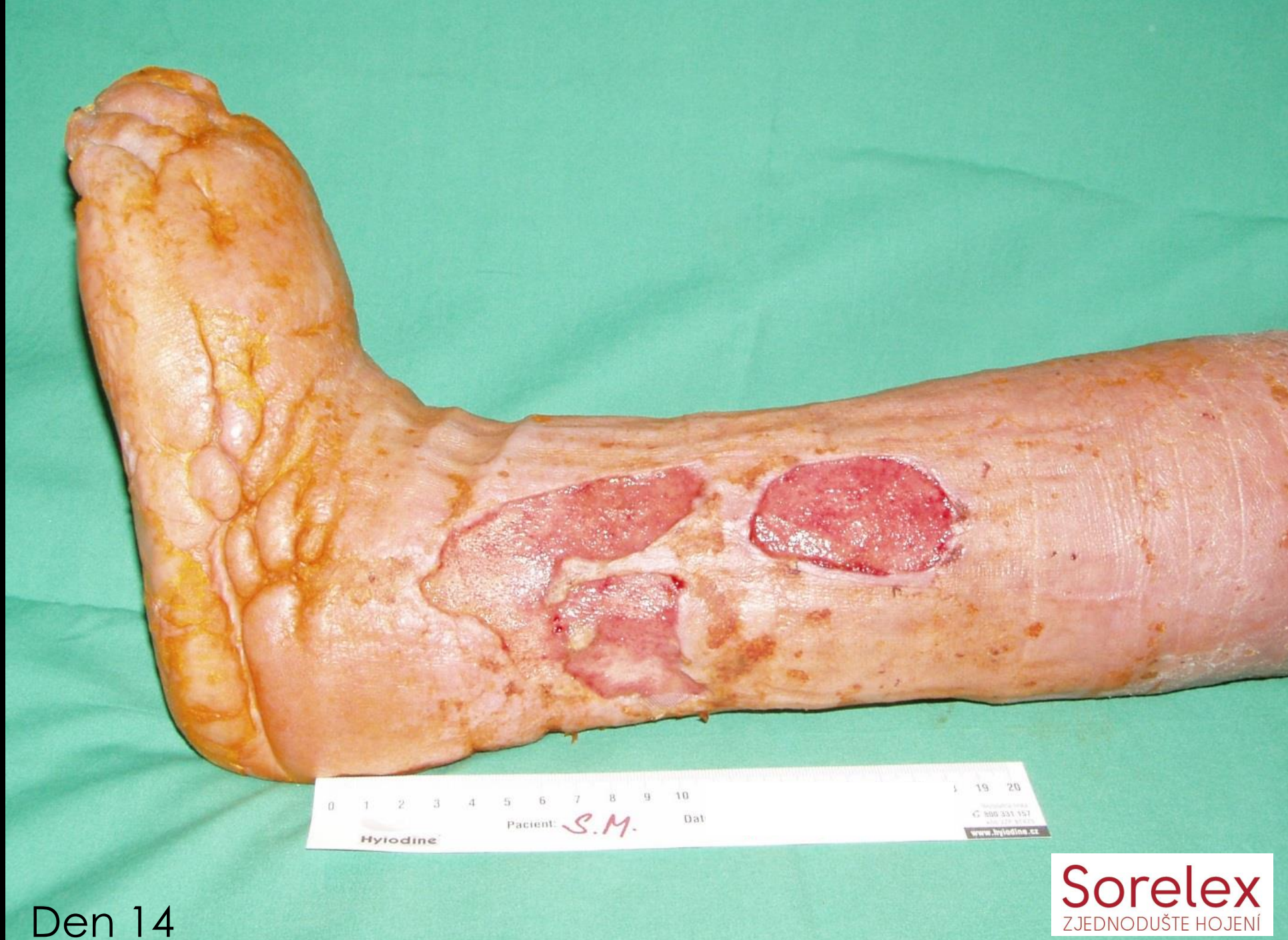

Den 14

Sorelex
ZJEDNODUŠTE HOJENÍ



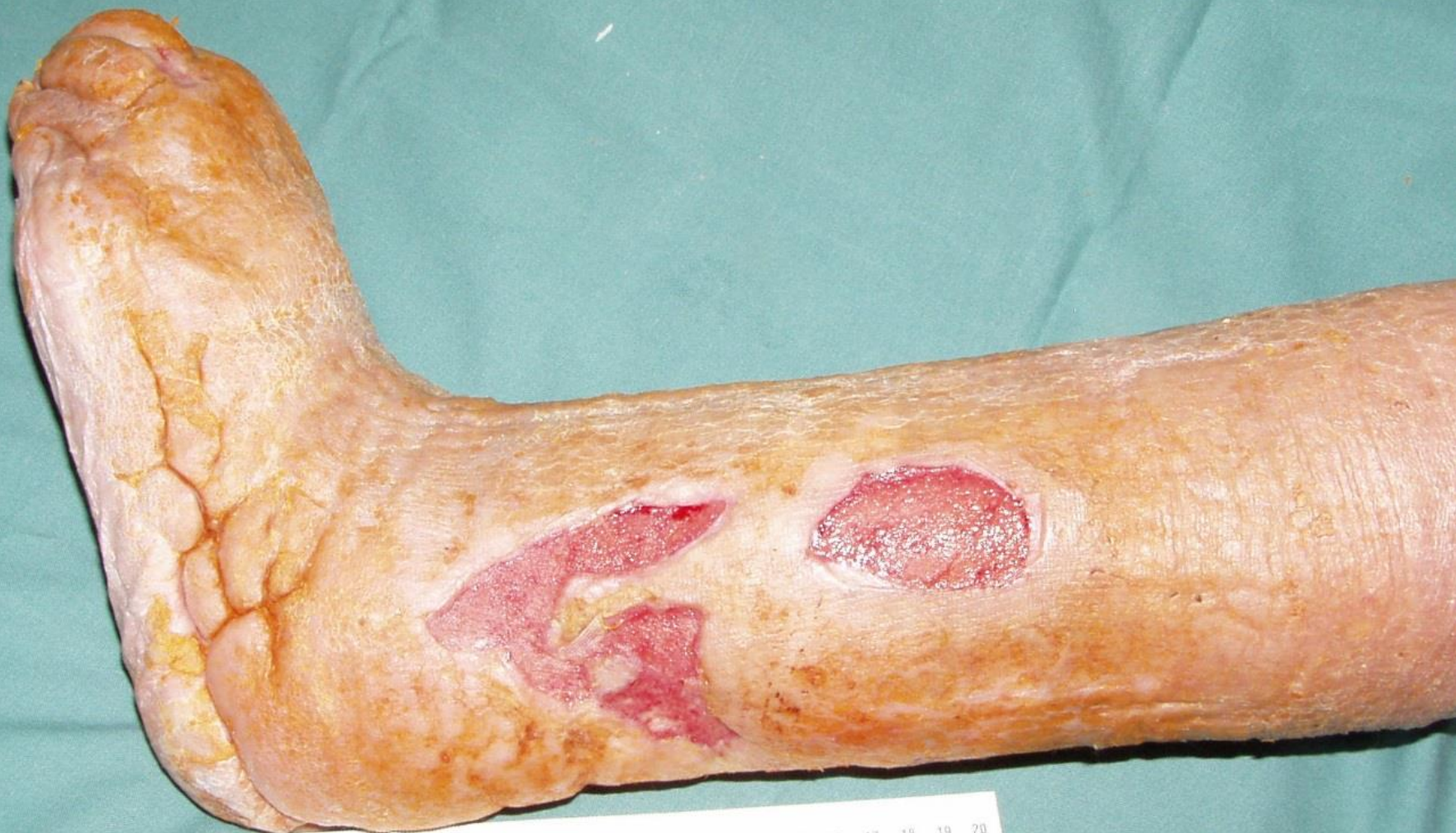

Den 34

Sorelex
ZJEDNODUŠTE HOJENÍ



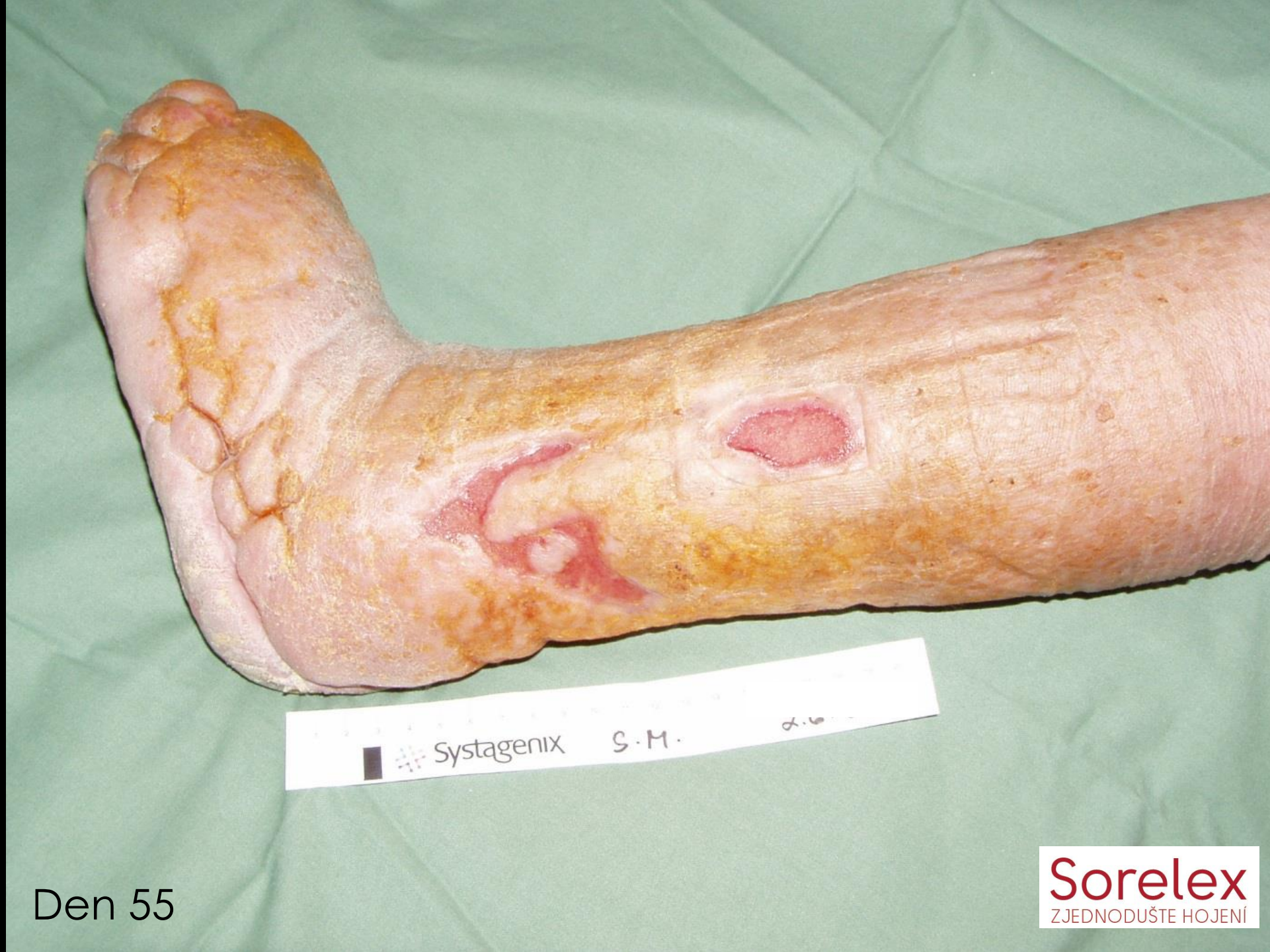

Den 55

Sorelex
ZJEDNODUŠTE HOJENÍ



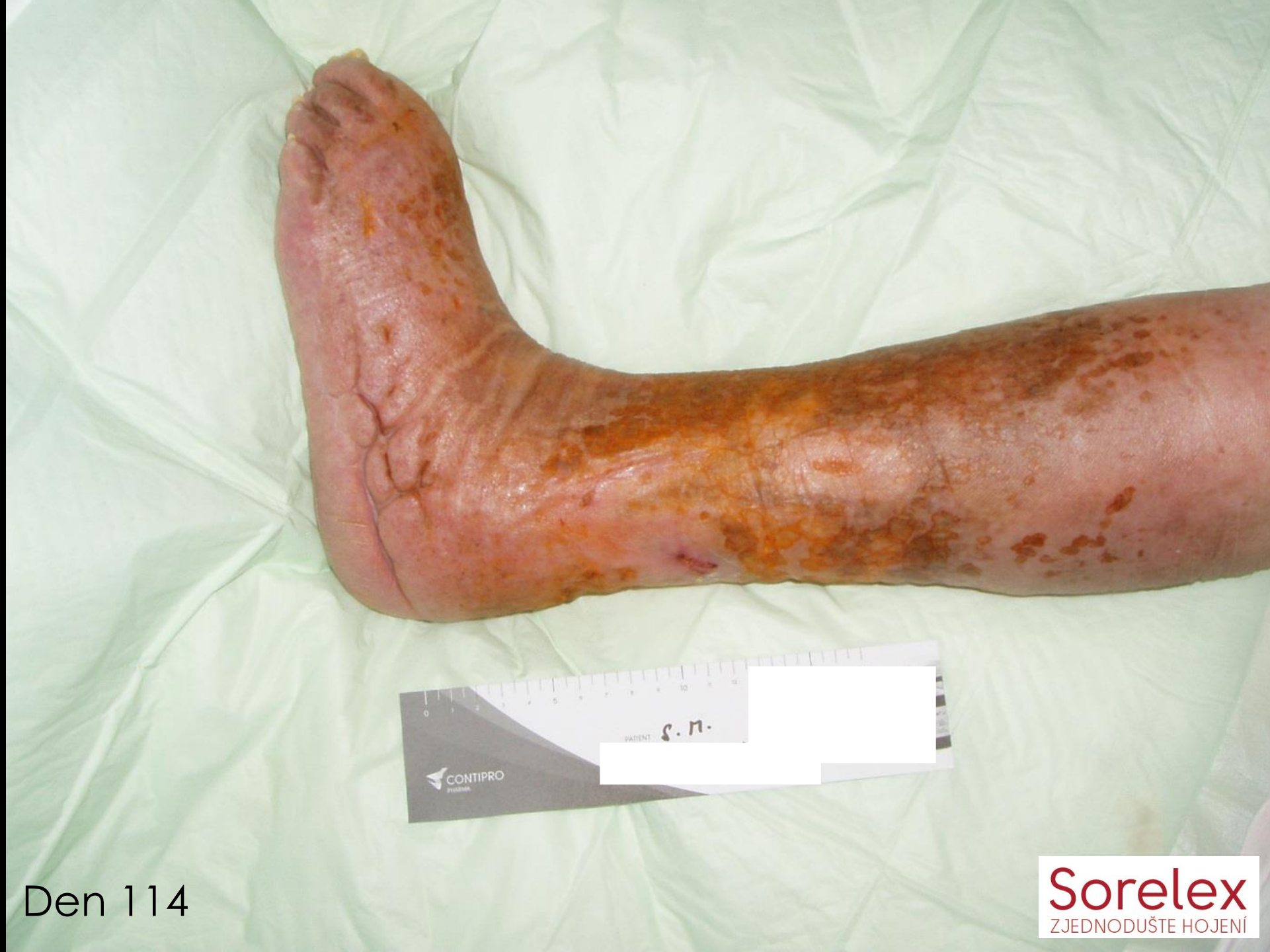

Den 114

Case VII - Leg ulcer

Patient VII: Chronic non-healing ulcer, instead of ulcer, is altered by fibrosis. The ulcer failed to heal for 5 years, wound healing until the final healed for a month



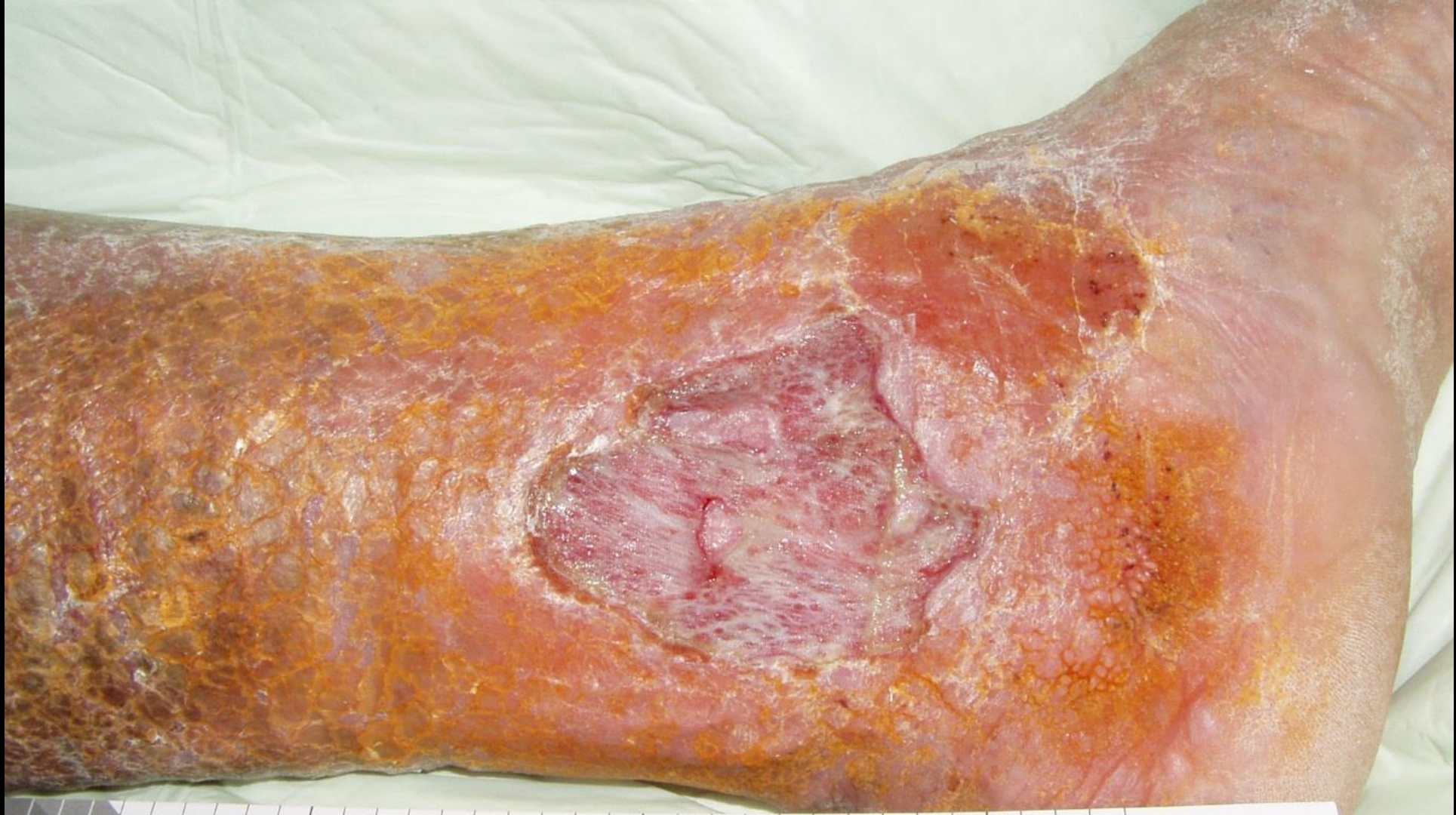

Den 0

PATIENT **C.F.**

ONTIPRO
A

D.

Sorelex
ZJEDNODUŠTE HOJENÍ



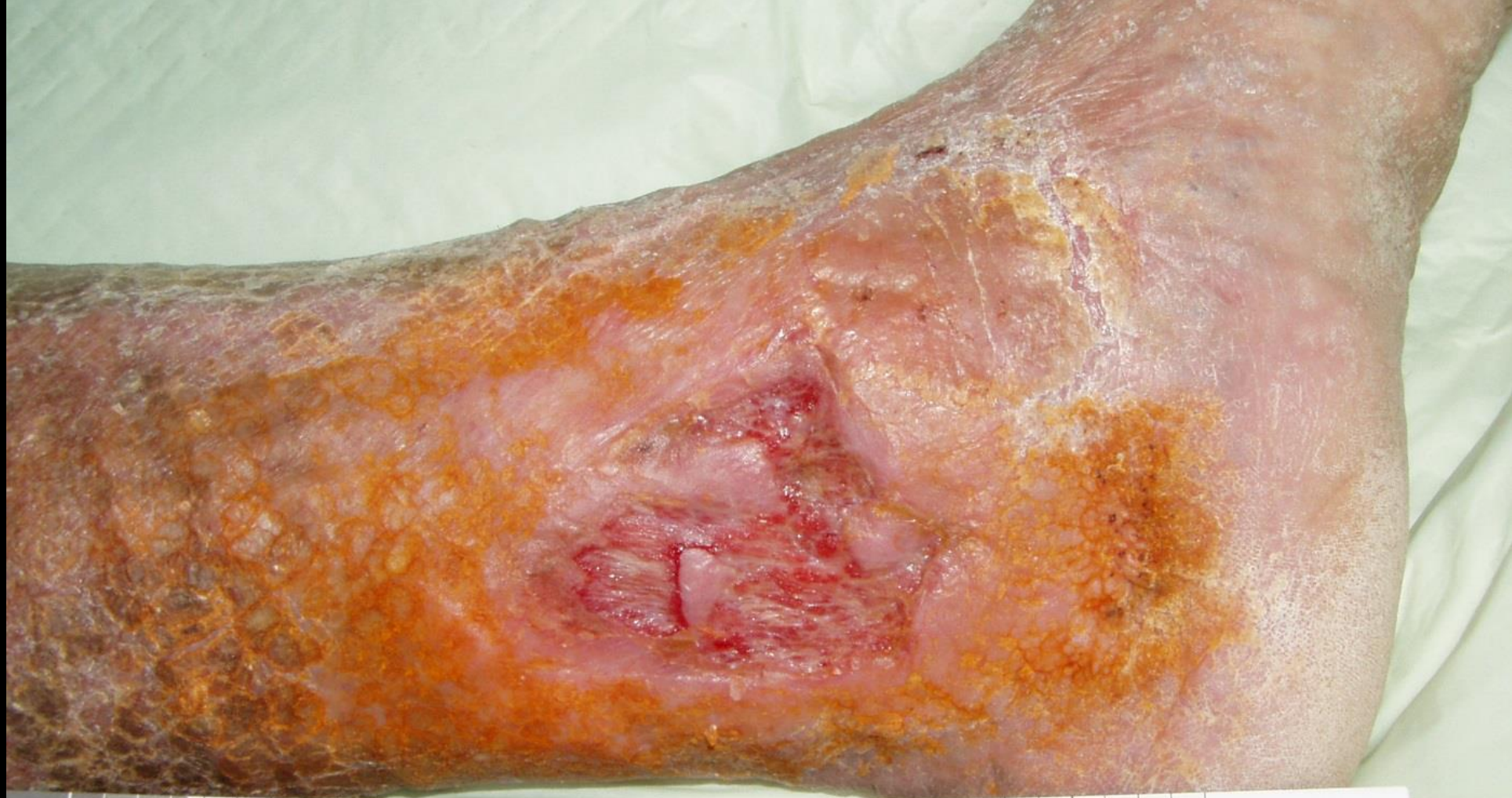

Den 14

  **CONTIPRO**
PHARMA

PATIENT

C. F.

DA

Sorelex
ZJEDNODUŠTE HOJENÍ



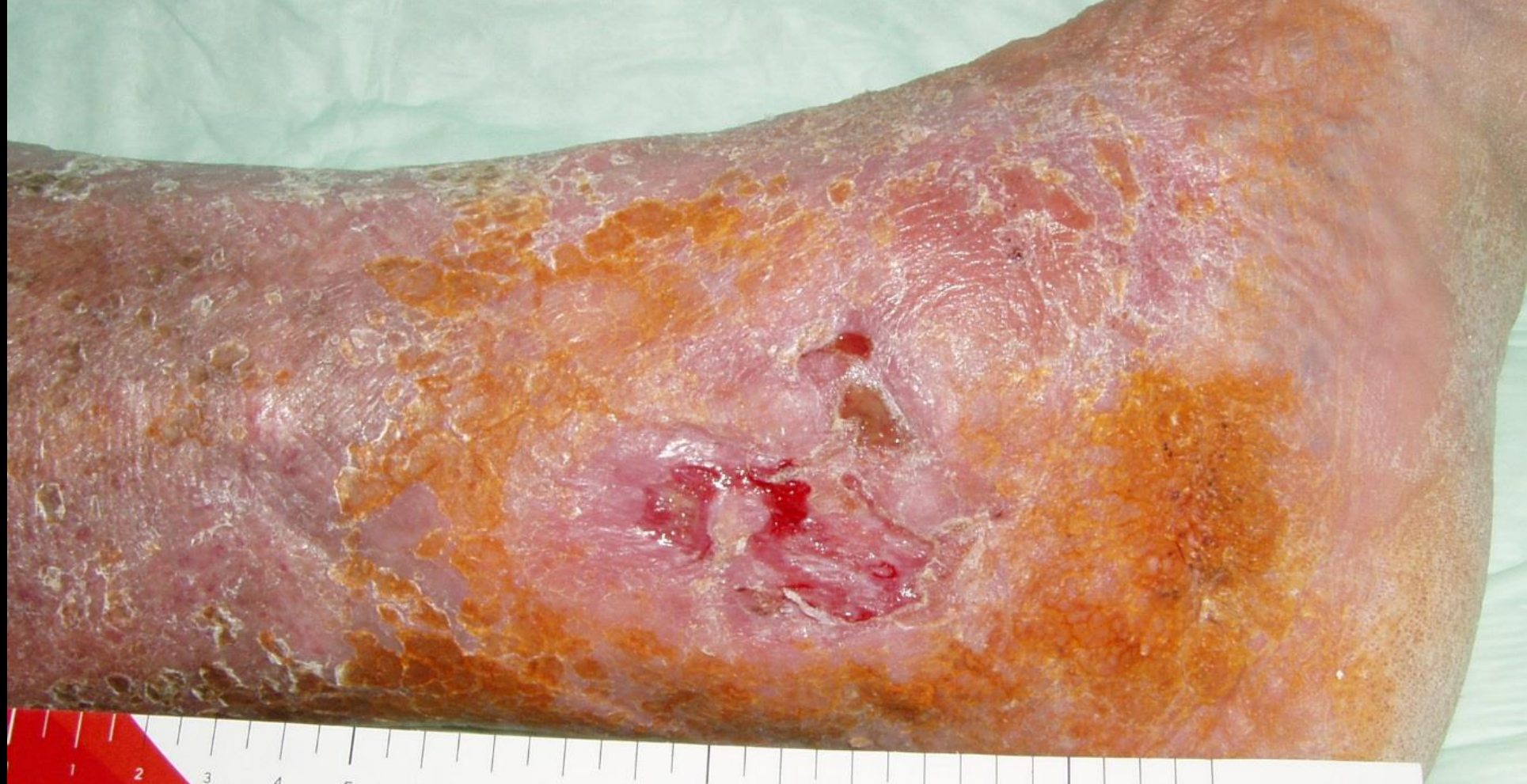

1 2 3 4 5 6 7 8 9 10 11 12 13 14 15 16 17

PATIENT **Č.F**

DATE

CONTIPRO
PHARMA

Den 28

Sorelex
ZJEDNODUŠTE HOJENÍ



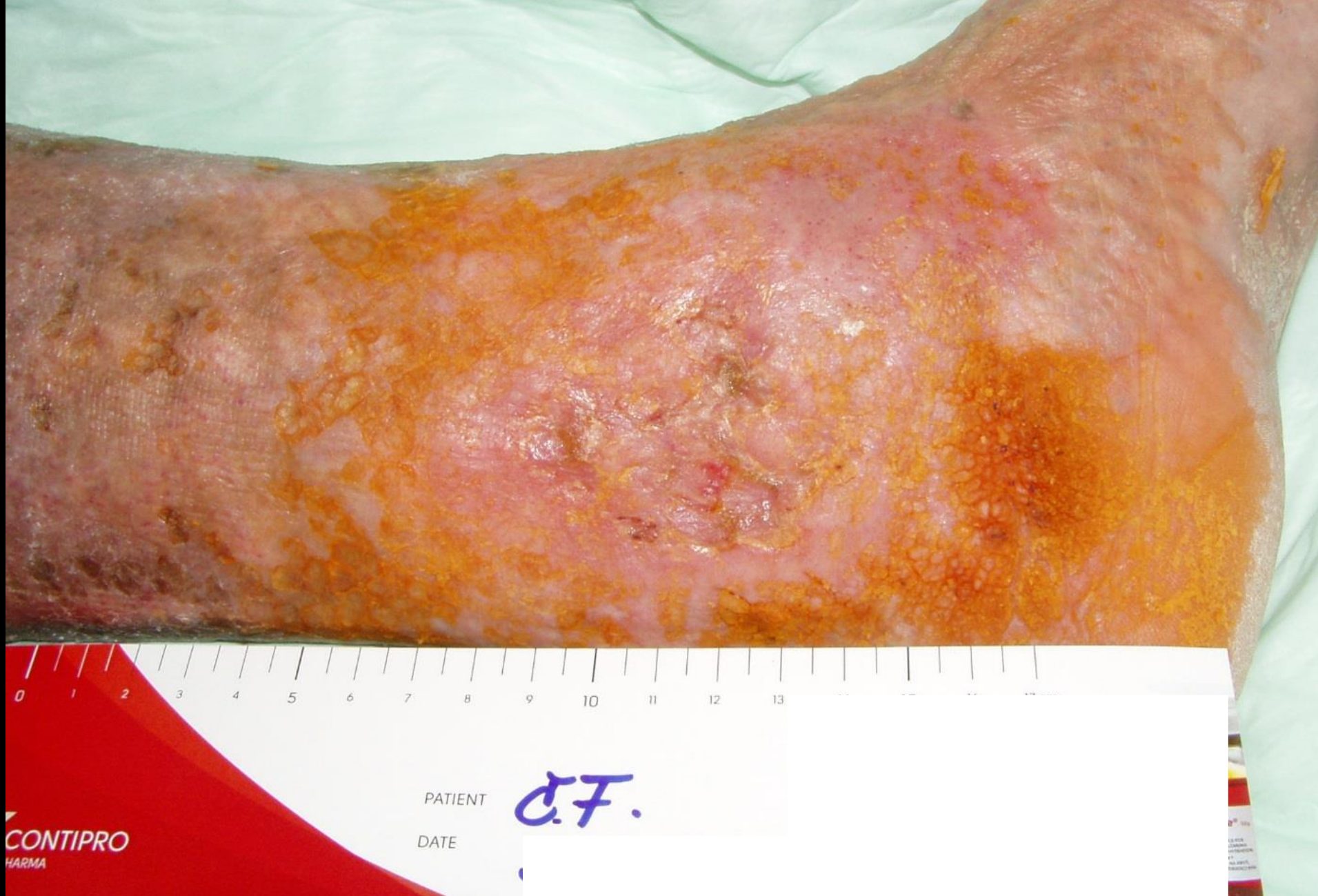

Den 35

Sorelex
ZJEDNODUŠTE HOJENÍ

Case VIII - Comparison with Ag dressing

Patient: female, 82, S.M.

Heavy left ankle arthroplasty, ischemic heart disease, chronic venous insufficiency, DM II type, obesity

The wound is unsuccessfully transplanted and unsuccessful and subsequent wound healing - a lot of materials tested



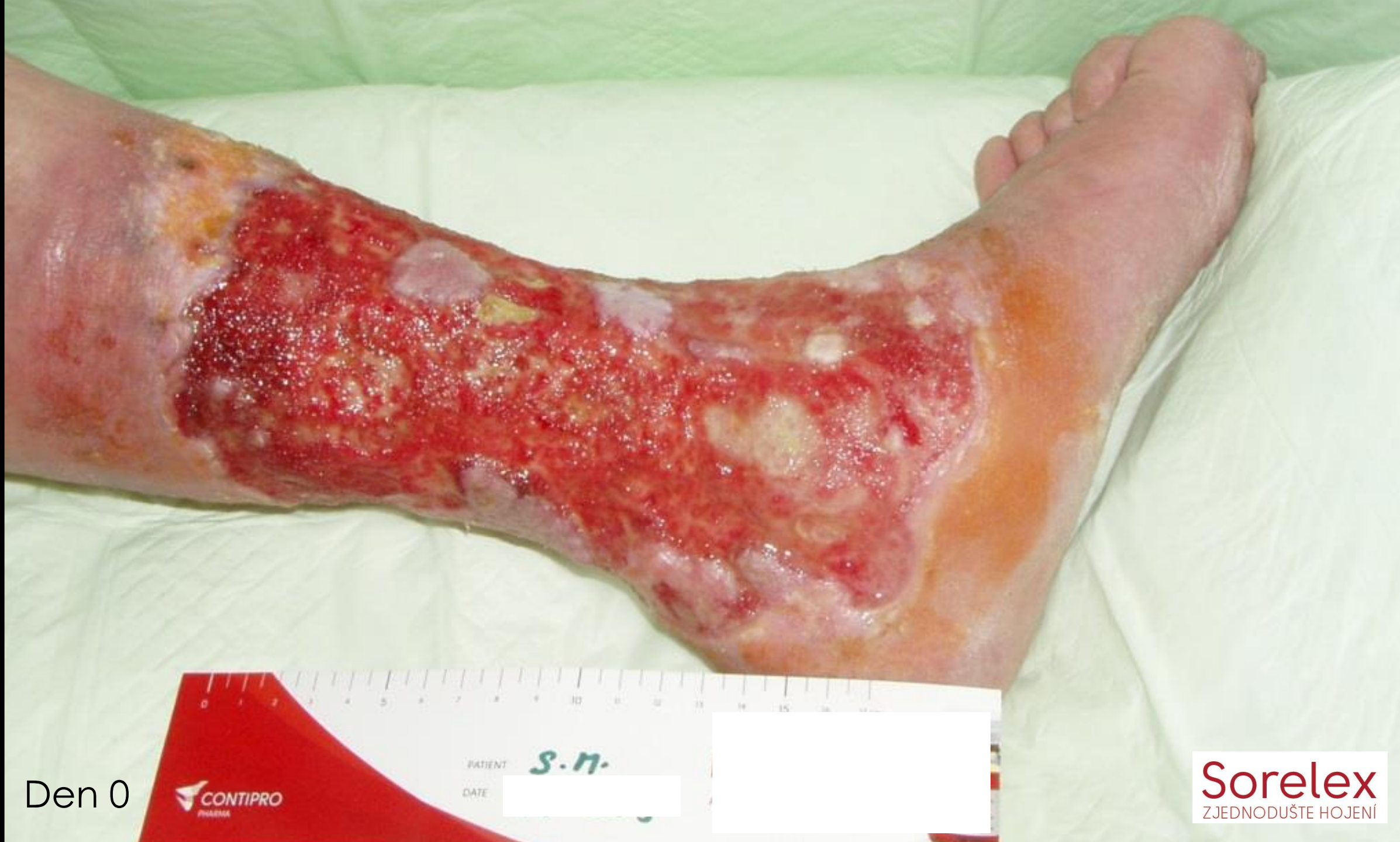

Den 0

  **CONTIPRO**
PHARMA

PATIENT *S.M.*
DATE

Sorelex
ZJEDNODUŠTE HOJENÍ



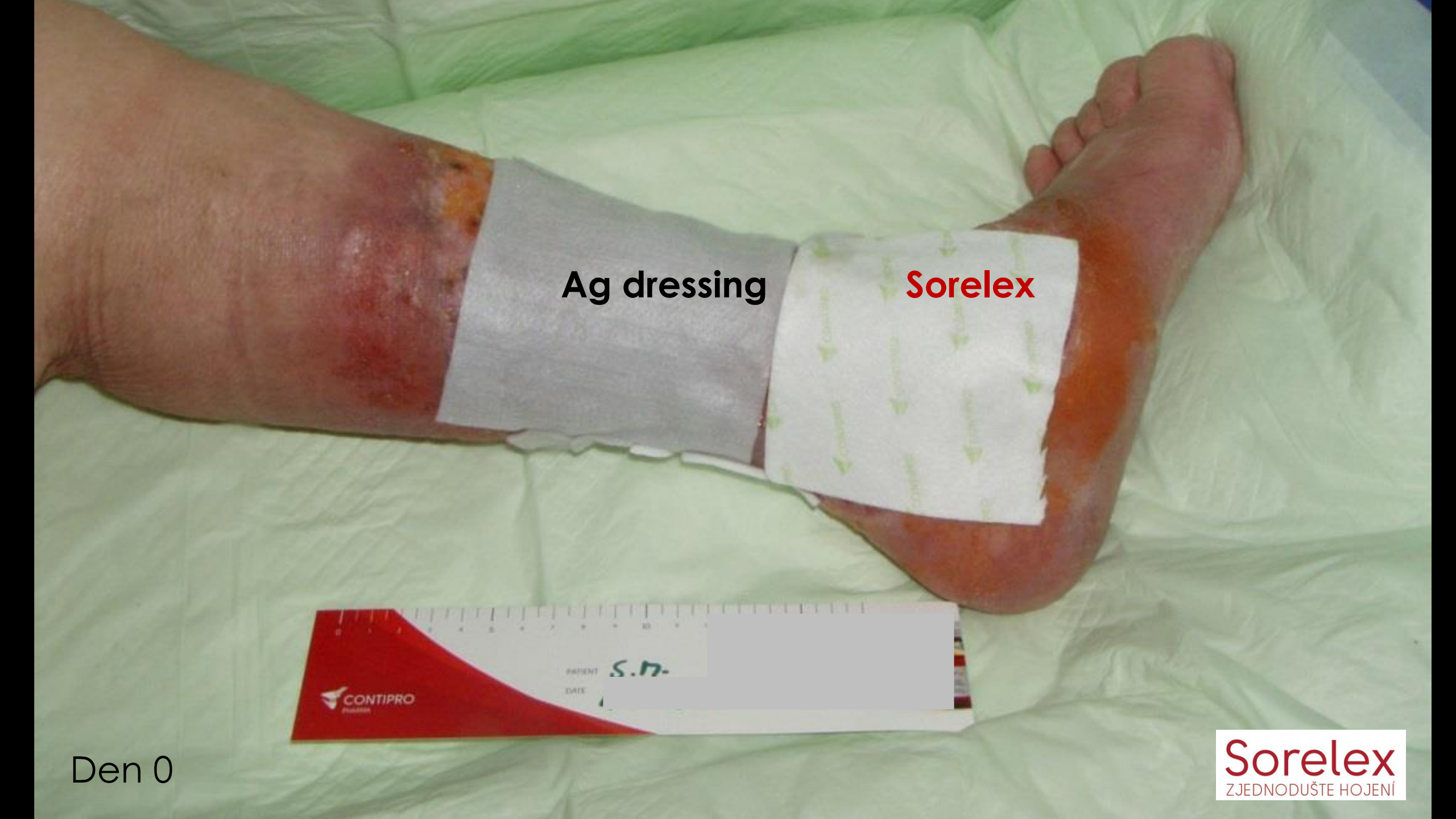

Ag dressing

Sorelex

Den 0

Sorelex
ZJEDNODUŠTE HOJENÍ

Ag dressing

Sorelex

Den 6



Sorelex
ZJEDNODUŠTE HOJENÍ

Ag dressing

Sorelex



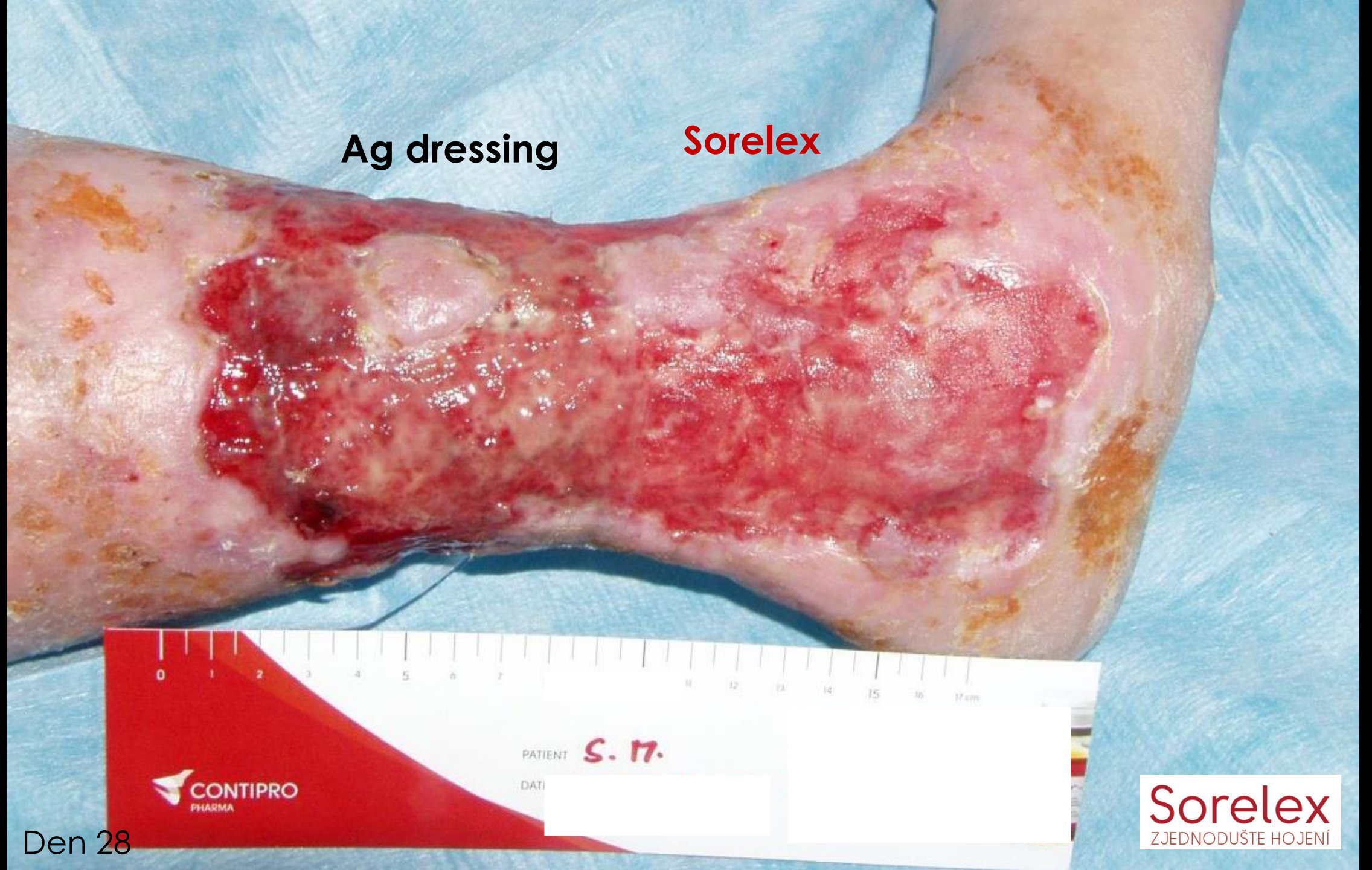

CONTIPRO
PHARMA

PATIENT **S. M.**

DATE

Sorelex
ZJEDNODUŠTE HOJENÍ

Den 28



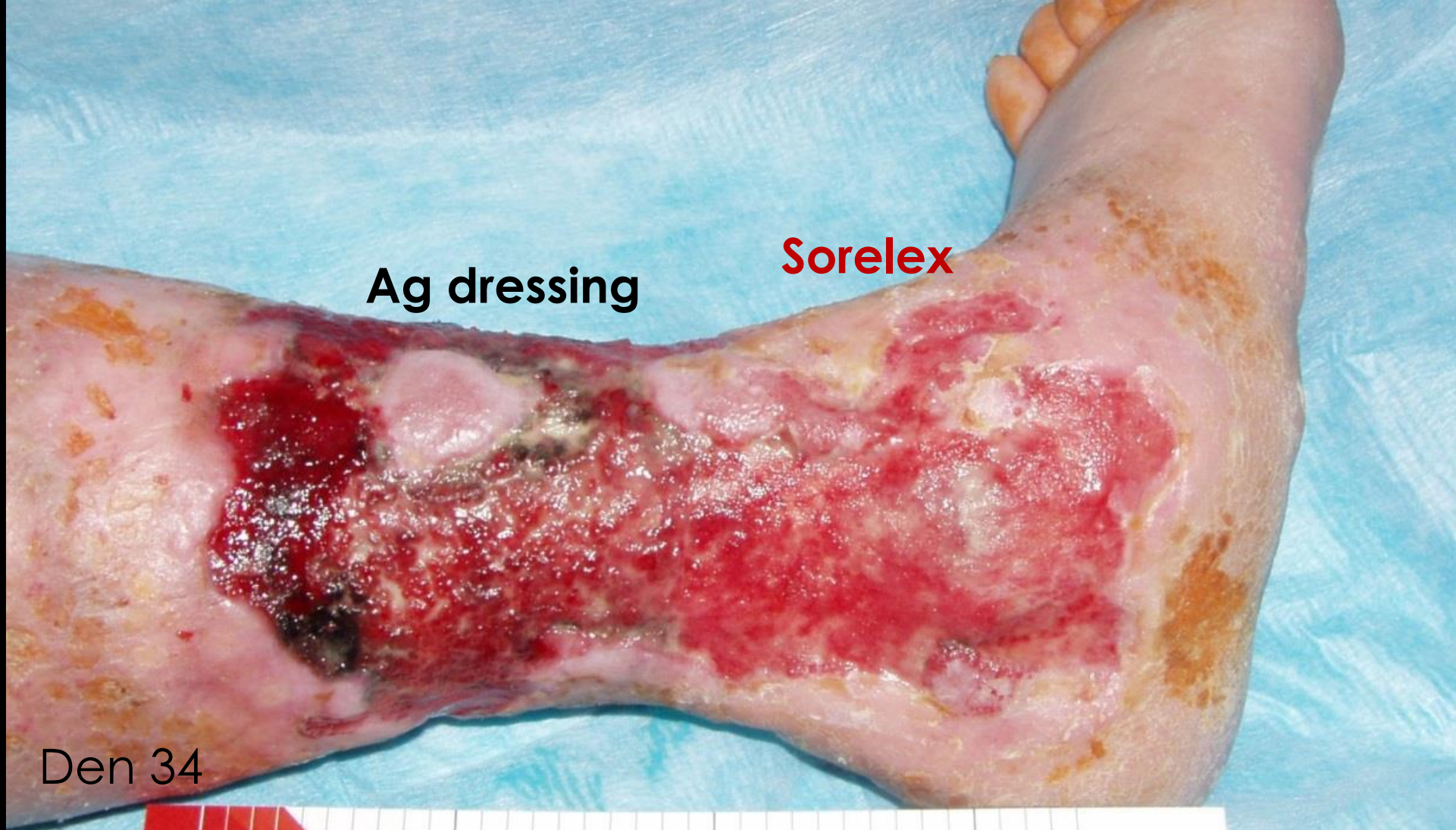

Ag dressing

Sorelex

Den 34



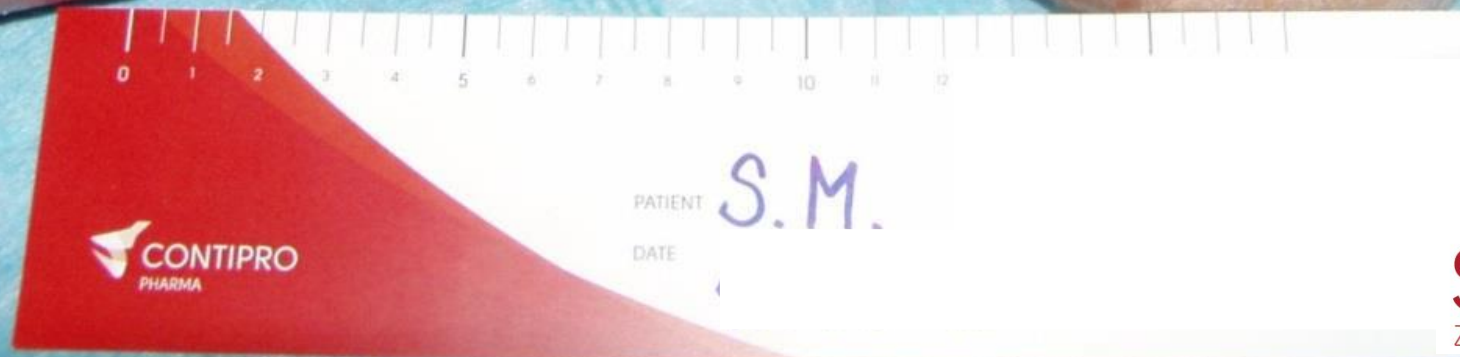

CONTIPRO
PHARMA

PATIENT

S.M.

DATE

Sorelex
ZJEDNODUŠTE HOJENÍ

Case IX - Comparison with Ag dressing



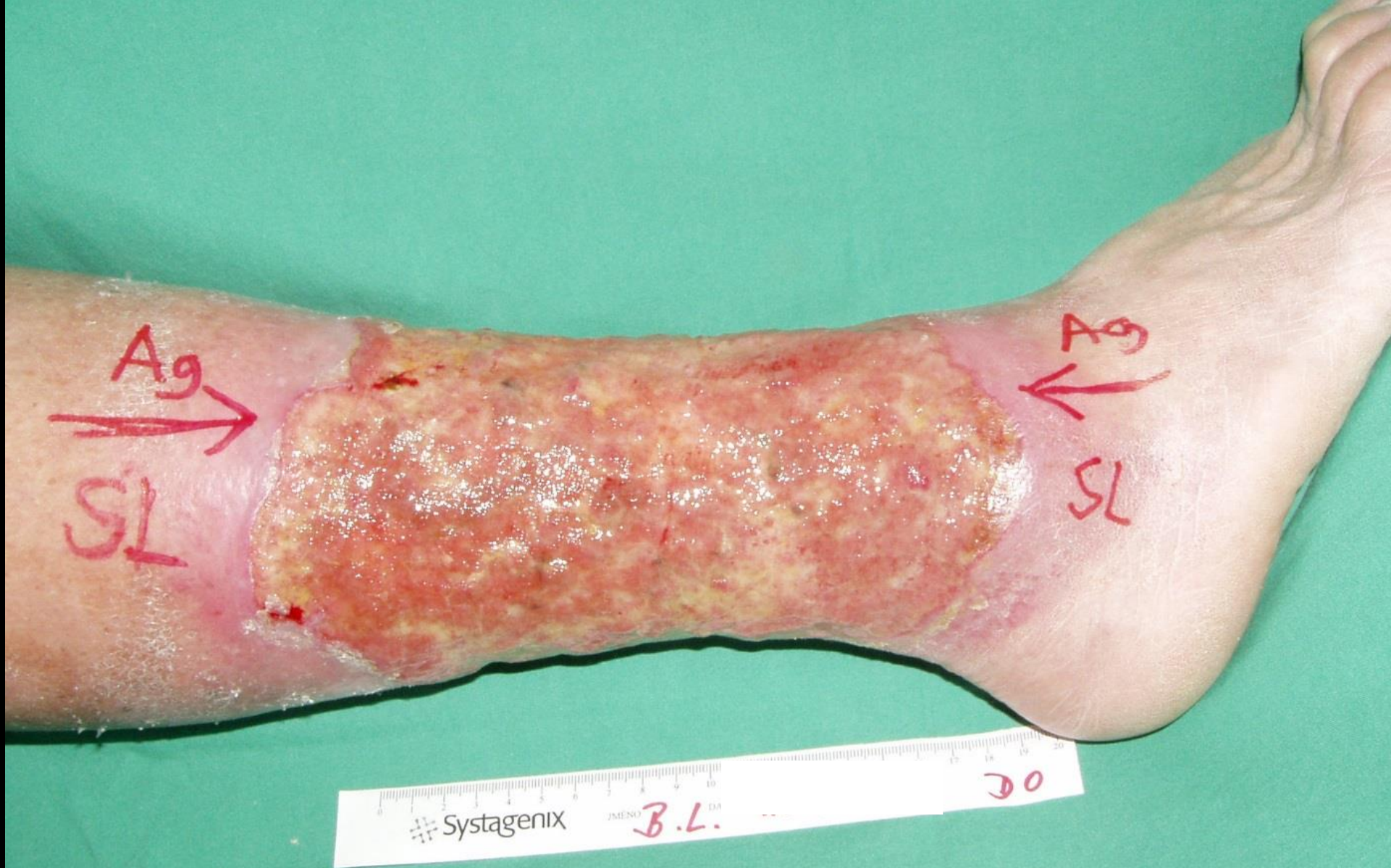

Den 0

Sorelex
ZJEDNODUŠTE HOJENÍ



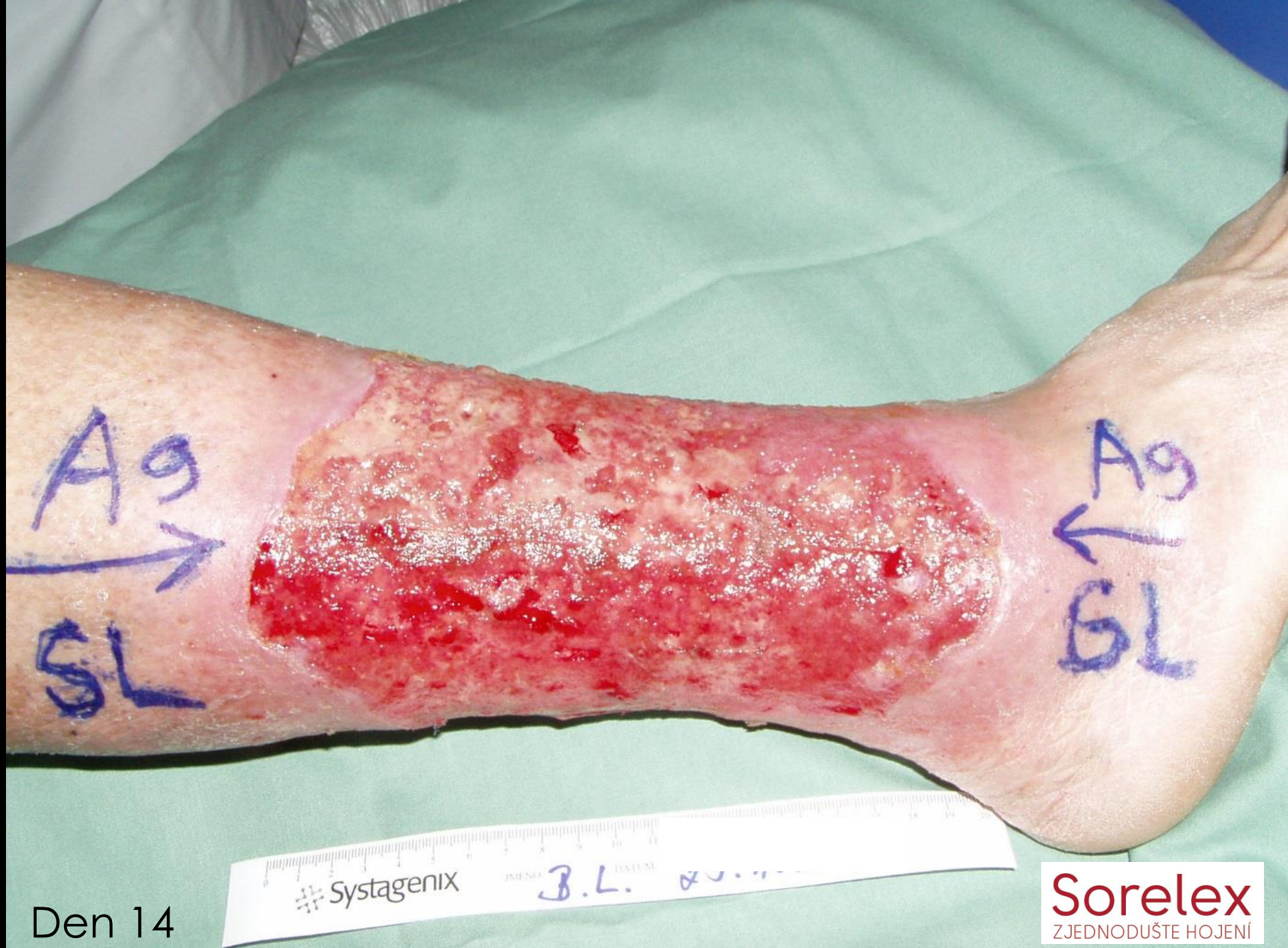

Den 14

Systagenix

B.L.

Sorelex
ZJEDNODUŠTE HOJENÍ



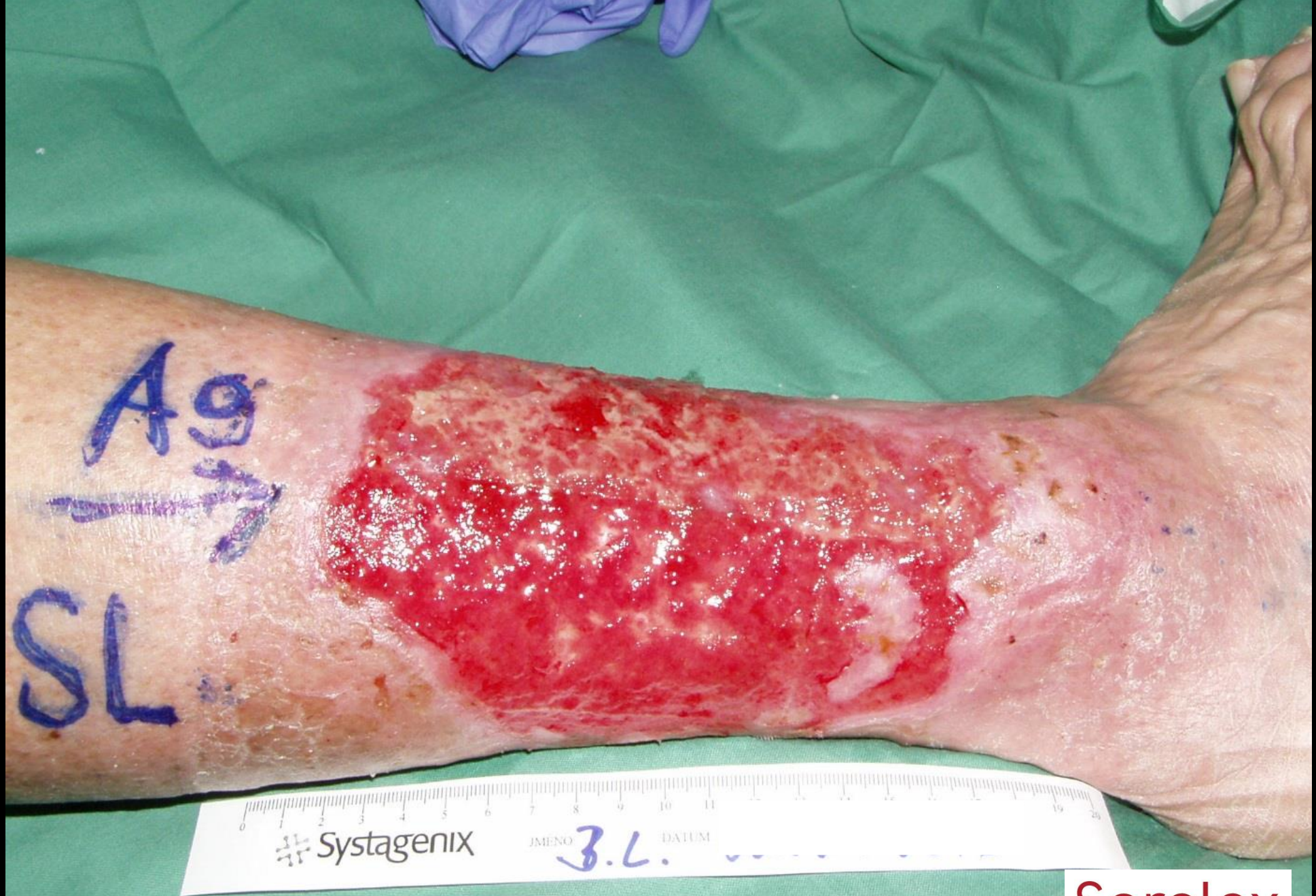

Den 41

Sorelex
ZJEDNODUŠTE HOJENÍ

Case X - Comparison with Ag dressing

Ag dressing

Sorelex

Den 0



   **CONTIPRO**
PHARMA

PATIENT

S. J.

DA

Sorelex
ZJEDNODUŠTE HOJENÍ

Ag dressing

Sorelex

Den 42

  **CONTIPRO**
PHARMA

PATIENT

S. J.

Sorelex
ZJEDNODUŠTE HOJENÍ

Case XI - Comparison with Ag dressing

Patient XI: male, 66 years old, obesity, DM II type, chronic venous insufficiency, coronary heart disease, peripheral arterial disease

Two non-healing wounds for 53 weeks, all previous treatments unsuccessful



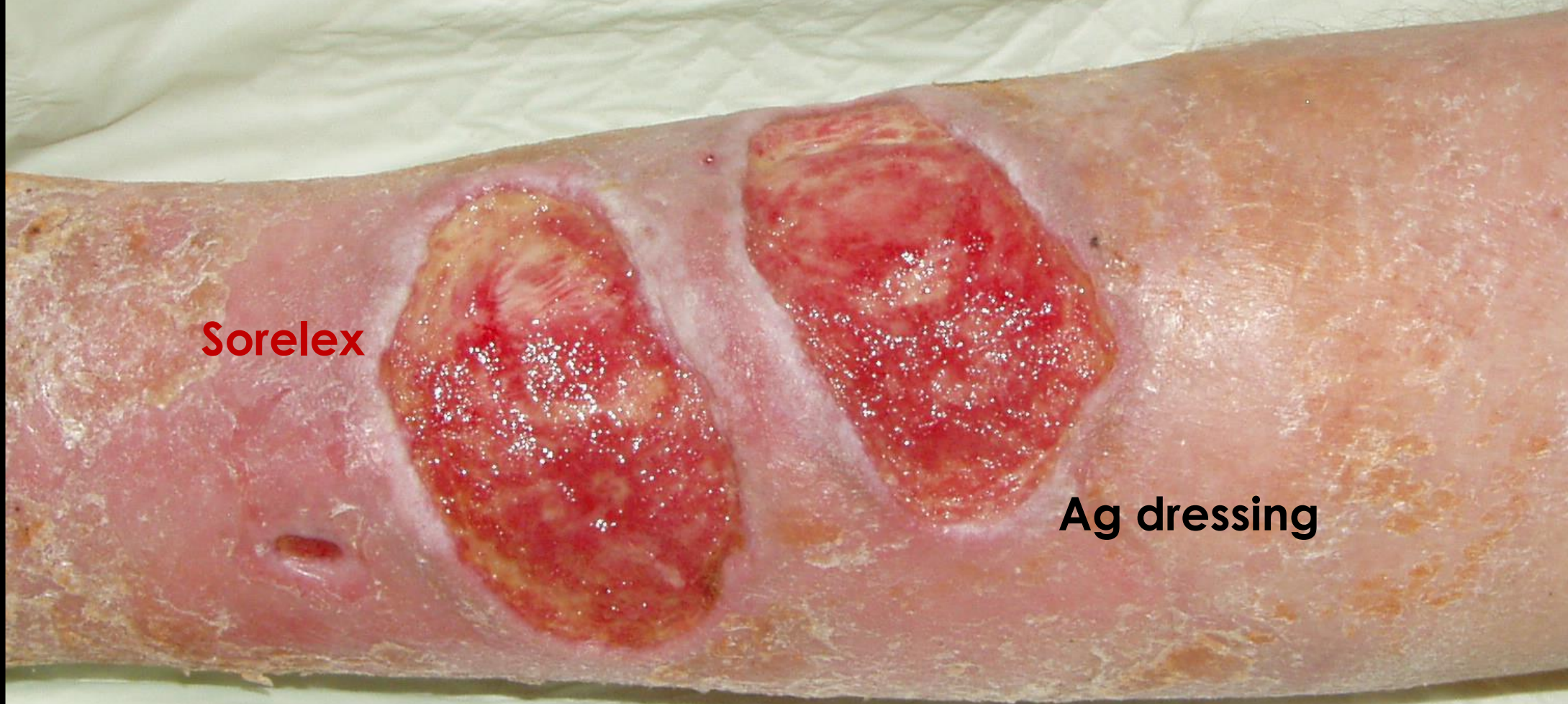

Den 0



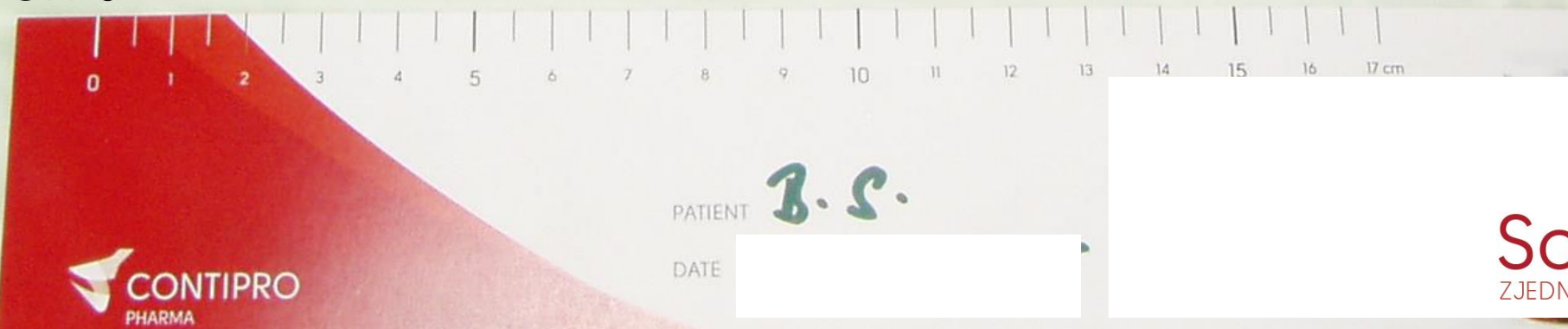

Sorelex
ZJEDNODUŠTE HOJENÍ

Sorelex

Ag dressing

Den 35

  **CONTIPRO**
PHARMA

PATIENT

B. M.

DATE

Sorelex
ZJEDNODUŠTE HOJENÍ



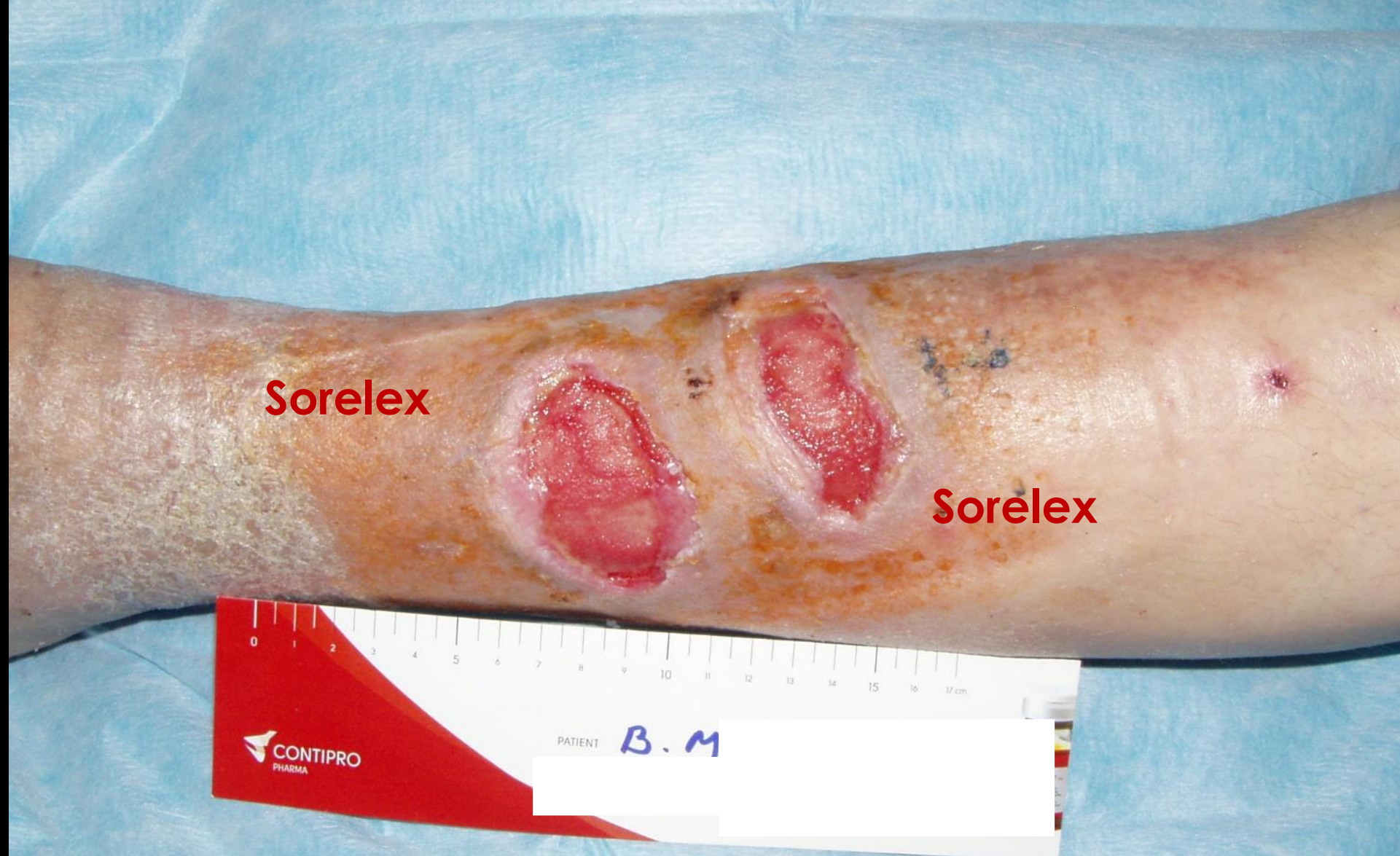

Den 47

Sorelex
ZJEDNODUŠTE HOJENÍ

Case Study XII - Skin transplantation



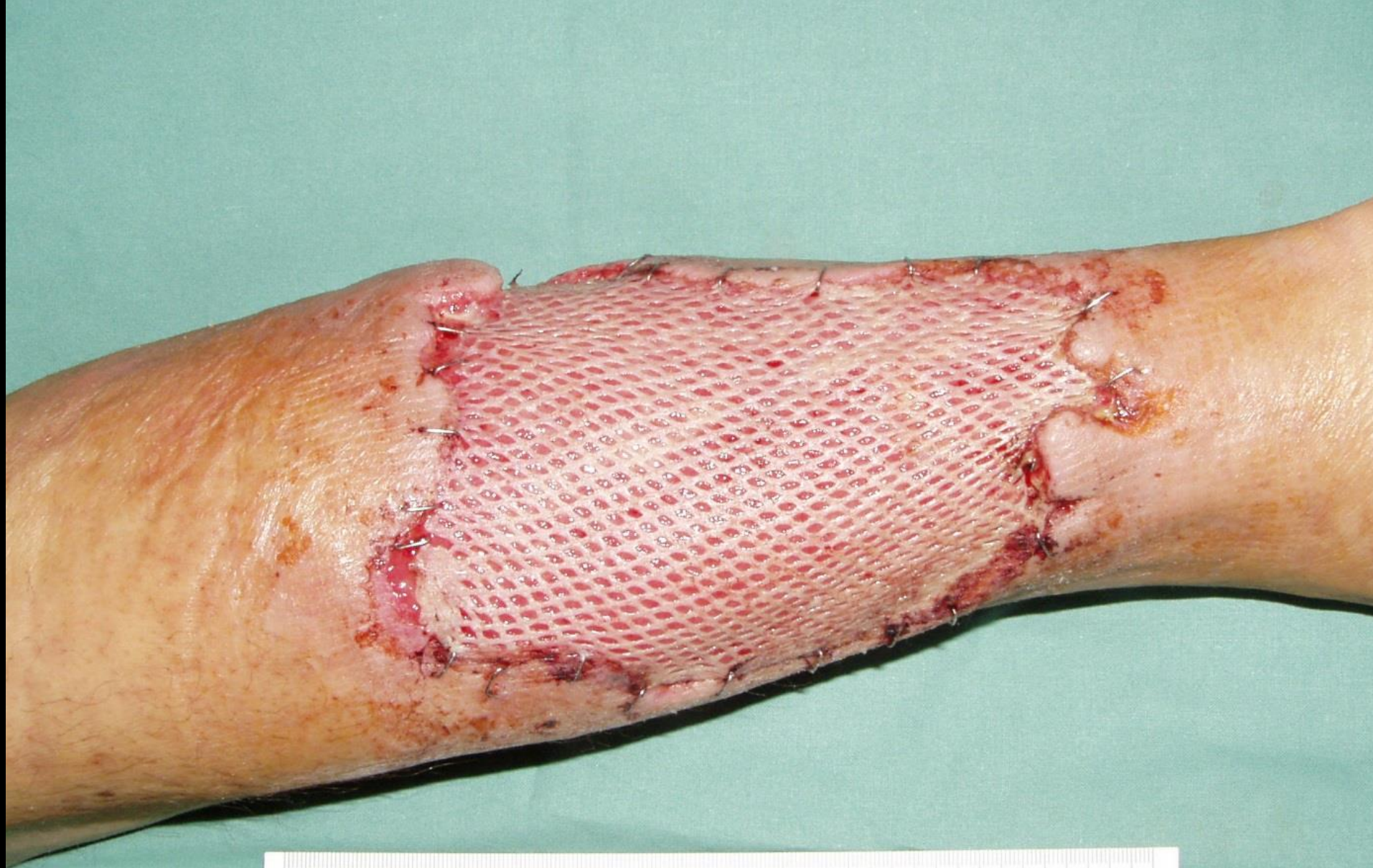

Den 0

Sorelex
ZJEDNODUŠTE HOJENÍ

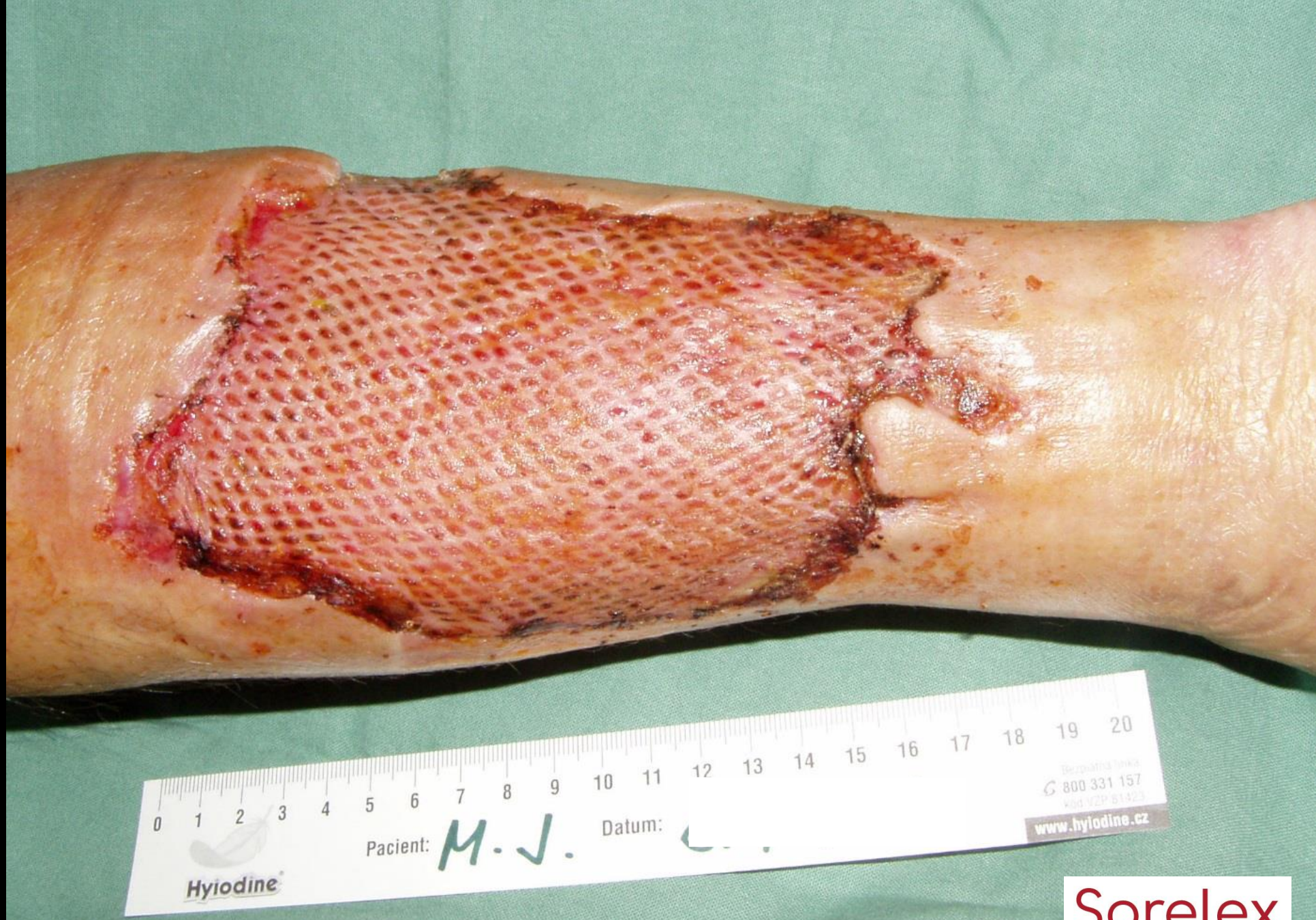

Den 6

Sorelex
ZJEDNODUŠTE HOJENÍ



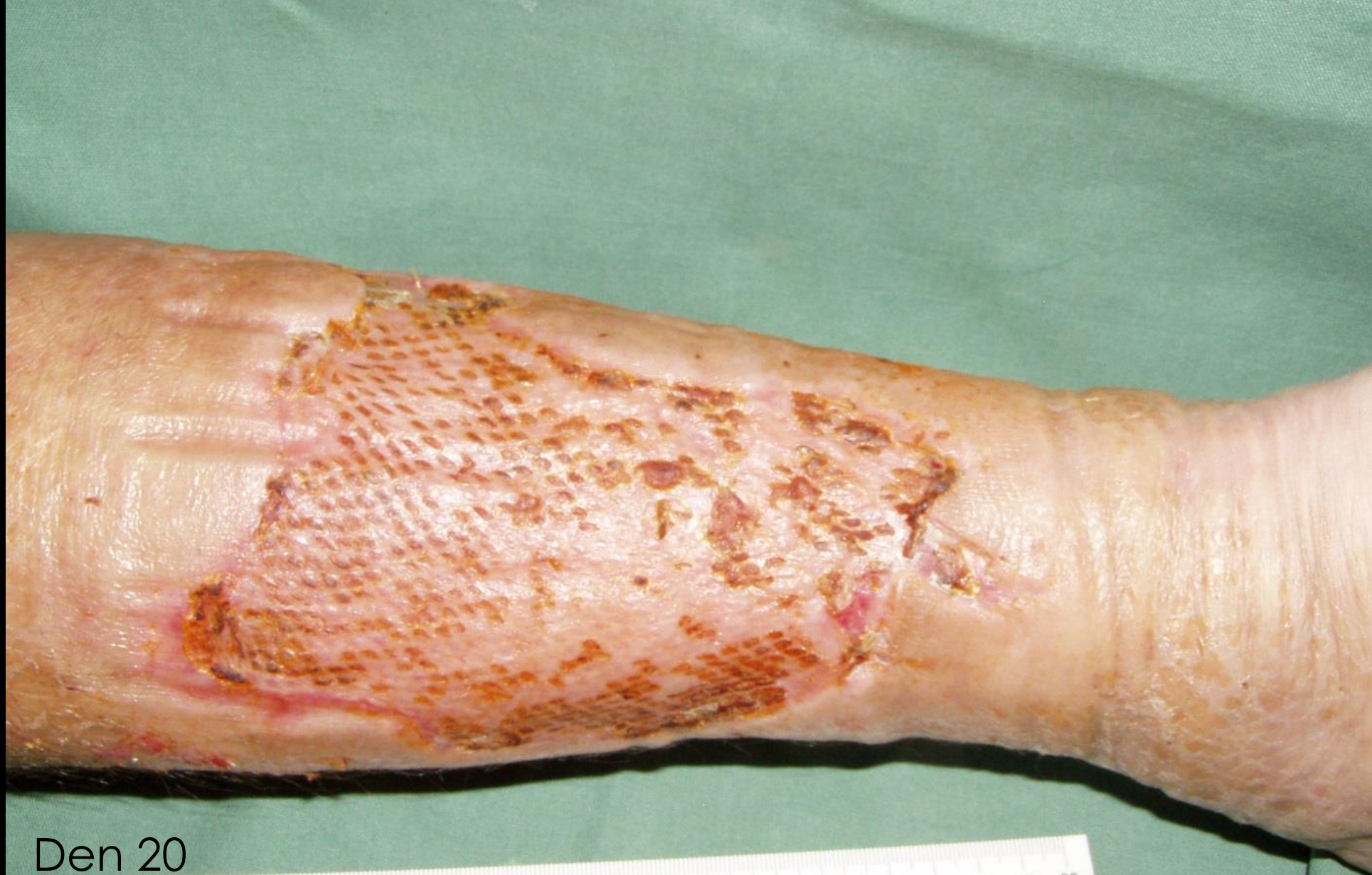

Den 20



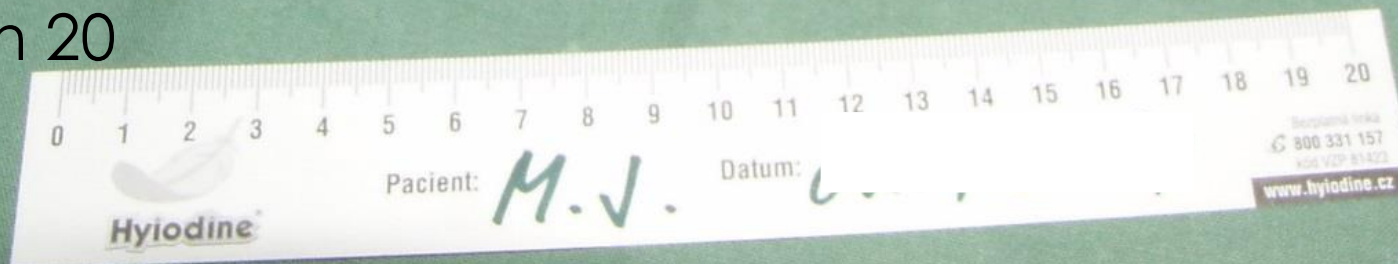

Sorelex
ZJEDNODUŠTE HOJENÍ



Sorelex
ZJEDNODUŠTE HOJENÍ

